Introduction

On the following pages, there are 2 versions of each of the in-class drawings from the Human Anatomy course, the first unlabeled and the second labeled.



That way, you can quiz yourselves!



Dissection 1: The Spine



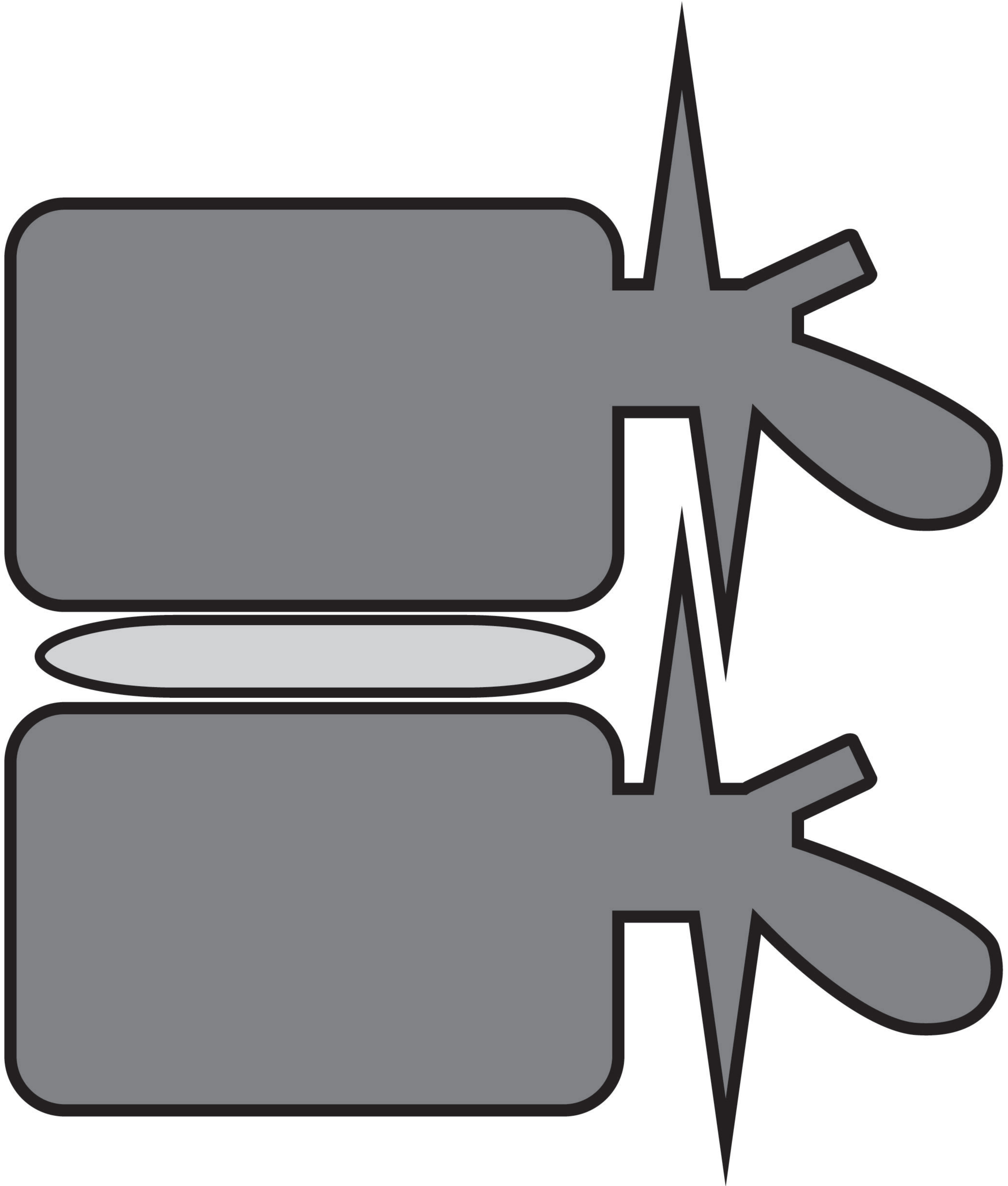

Dissection 1: The Spine



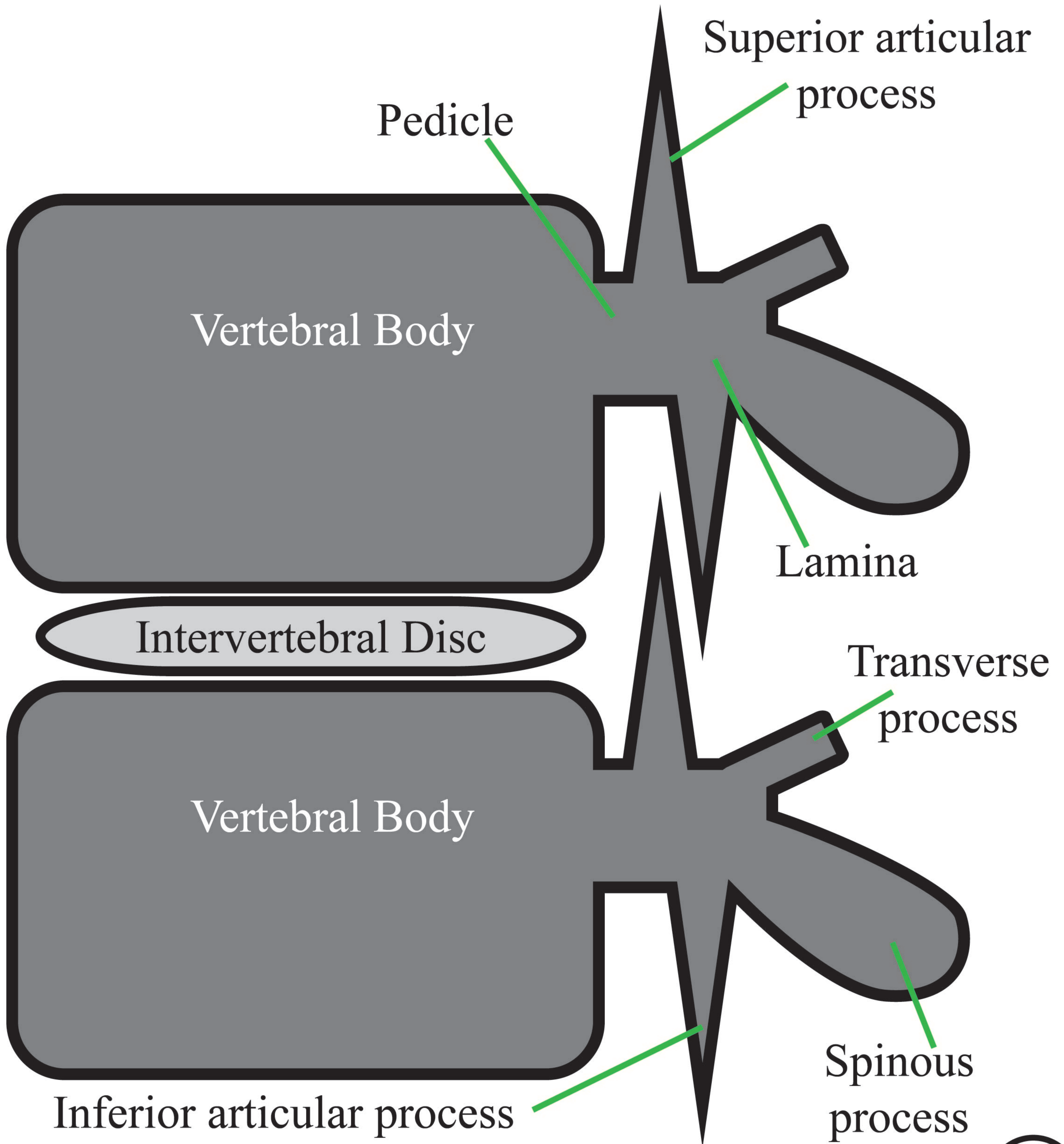

Dissection 2: The Knee



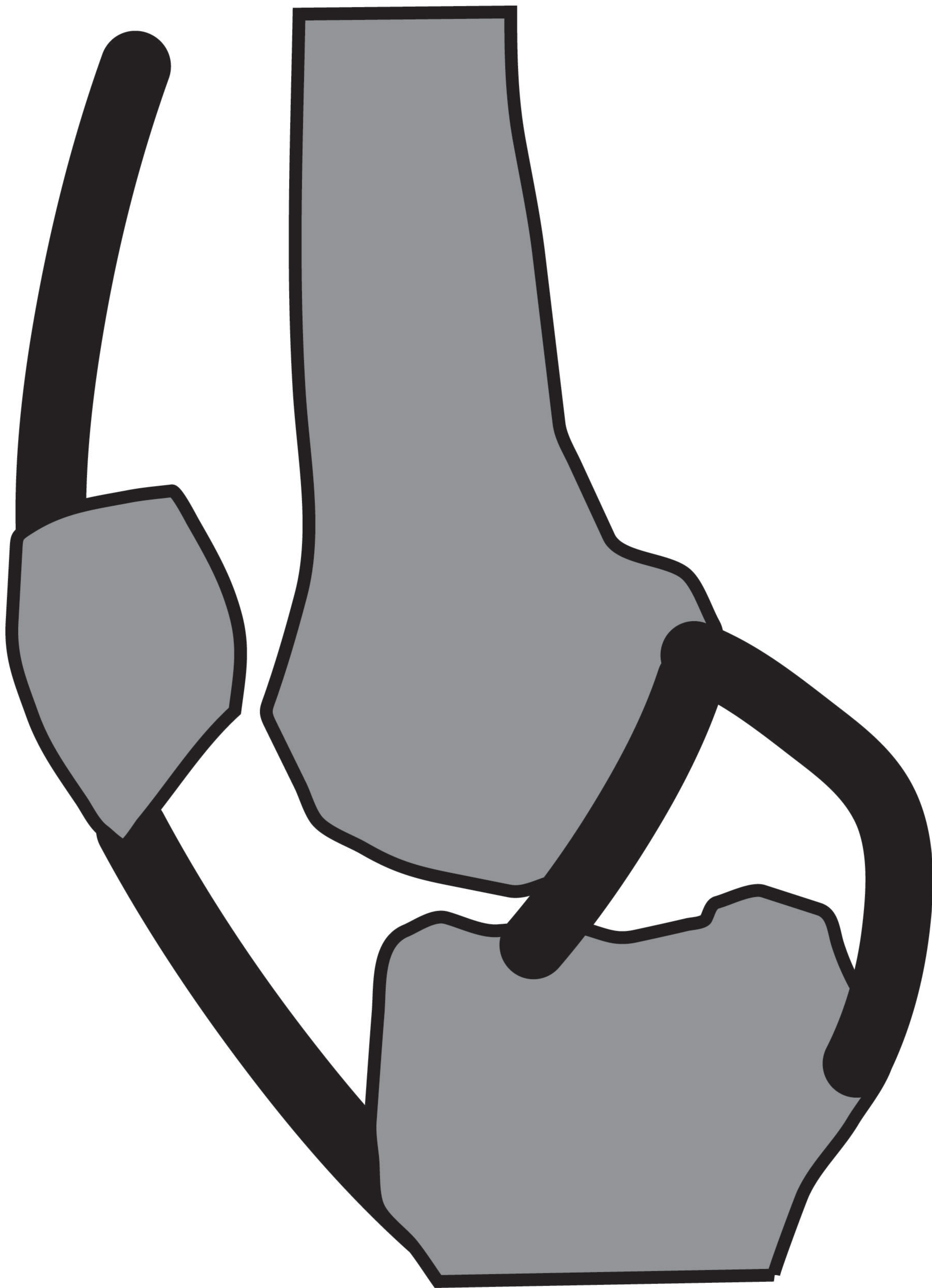

Dissection 2: The Knee



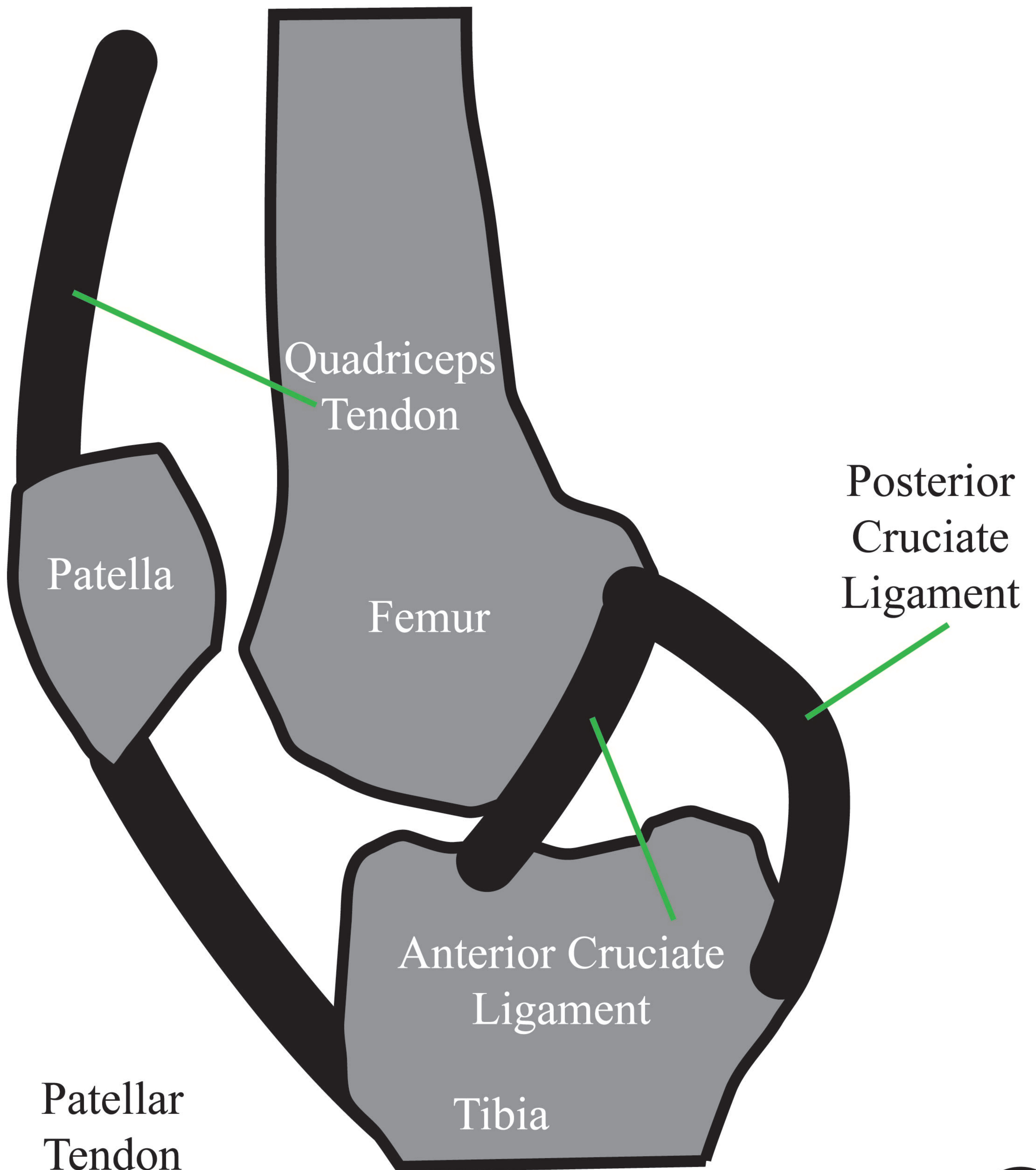

Dissection 3: The Ankle



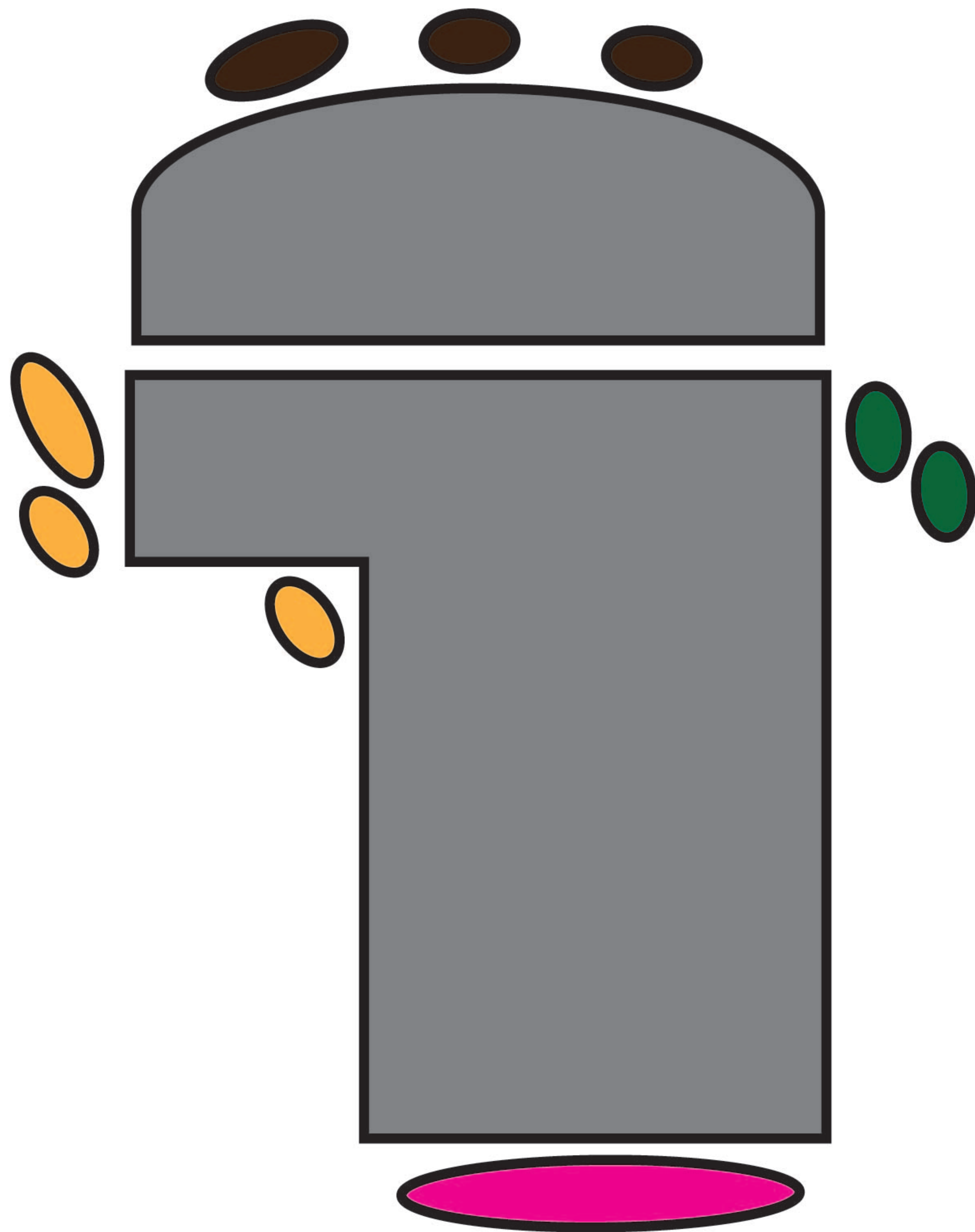

Dissection 3: The Ankle



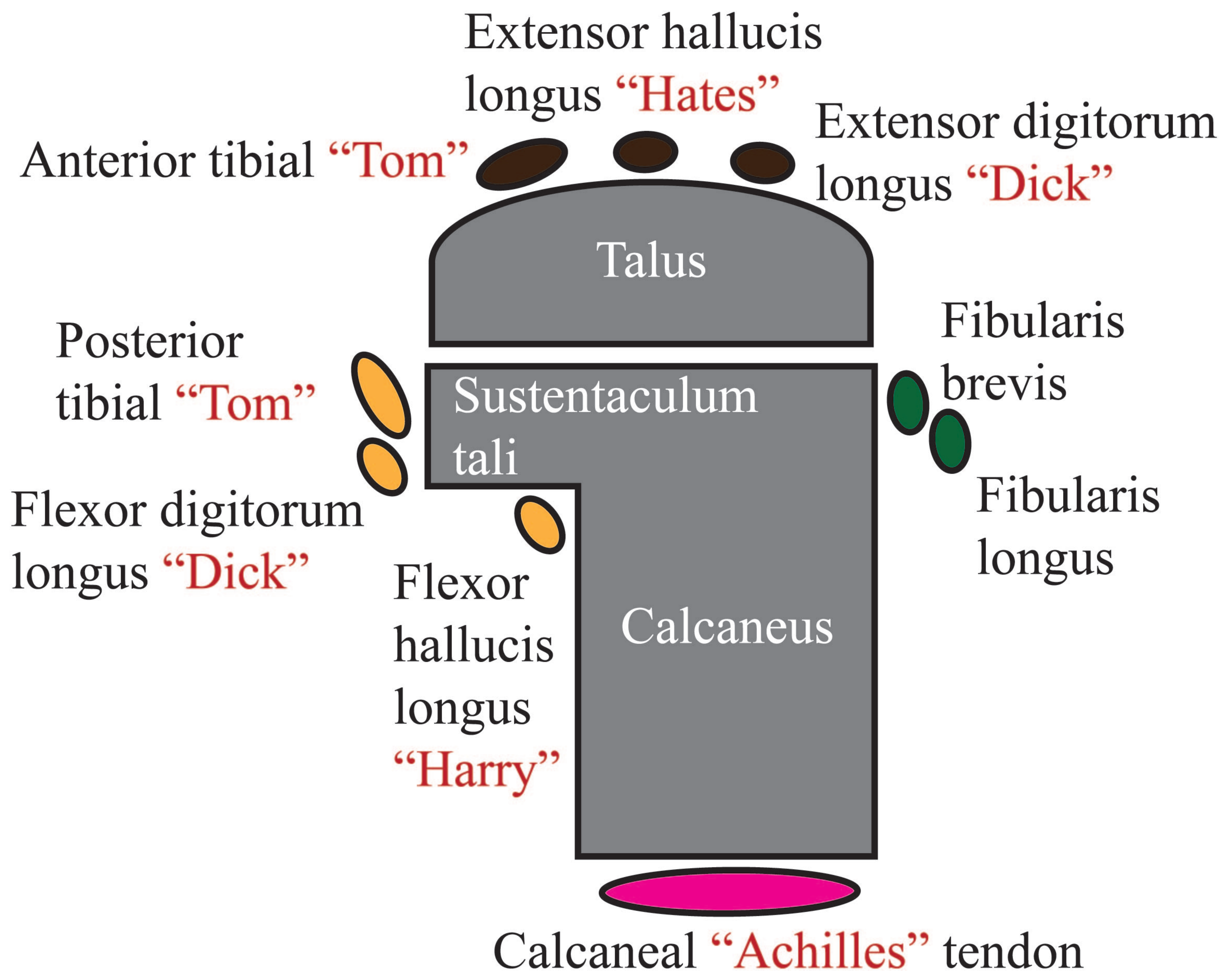

Dissection 4: The Aorta



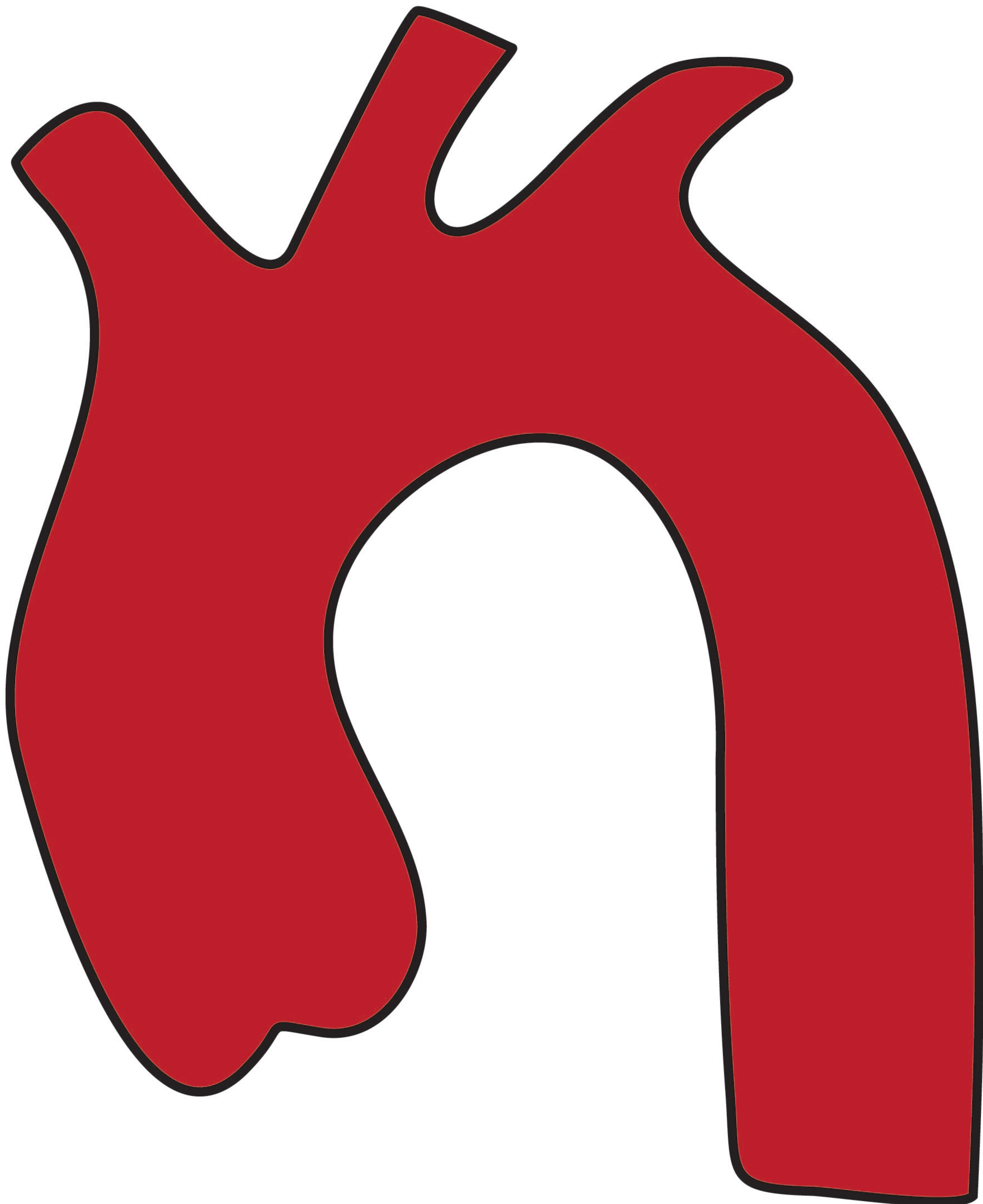

Dissection 4: The Aorta



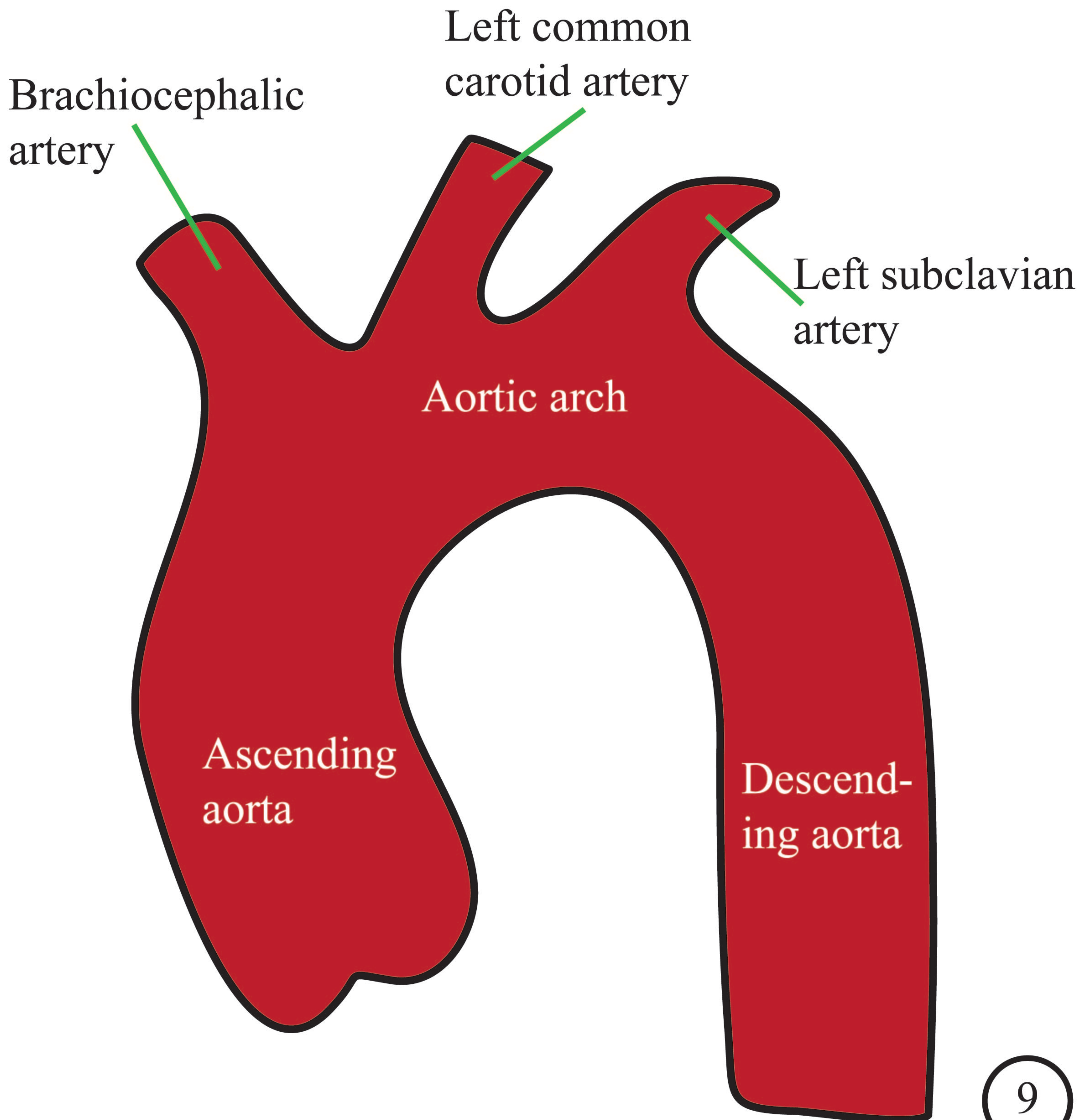

Dissection 5: The Scapula



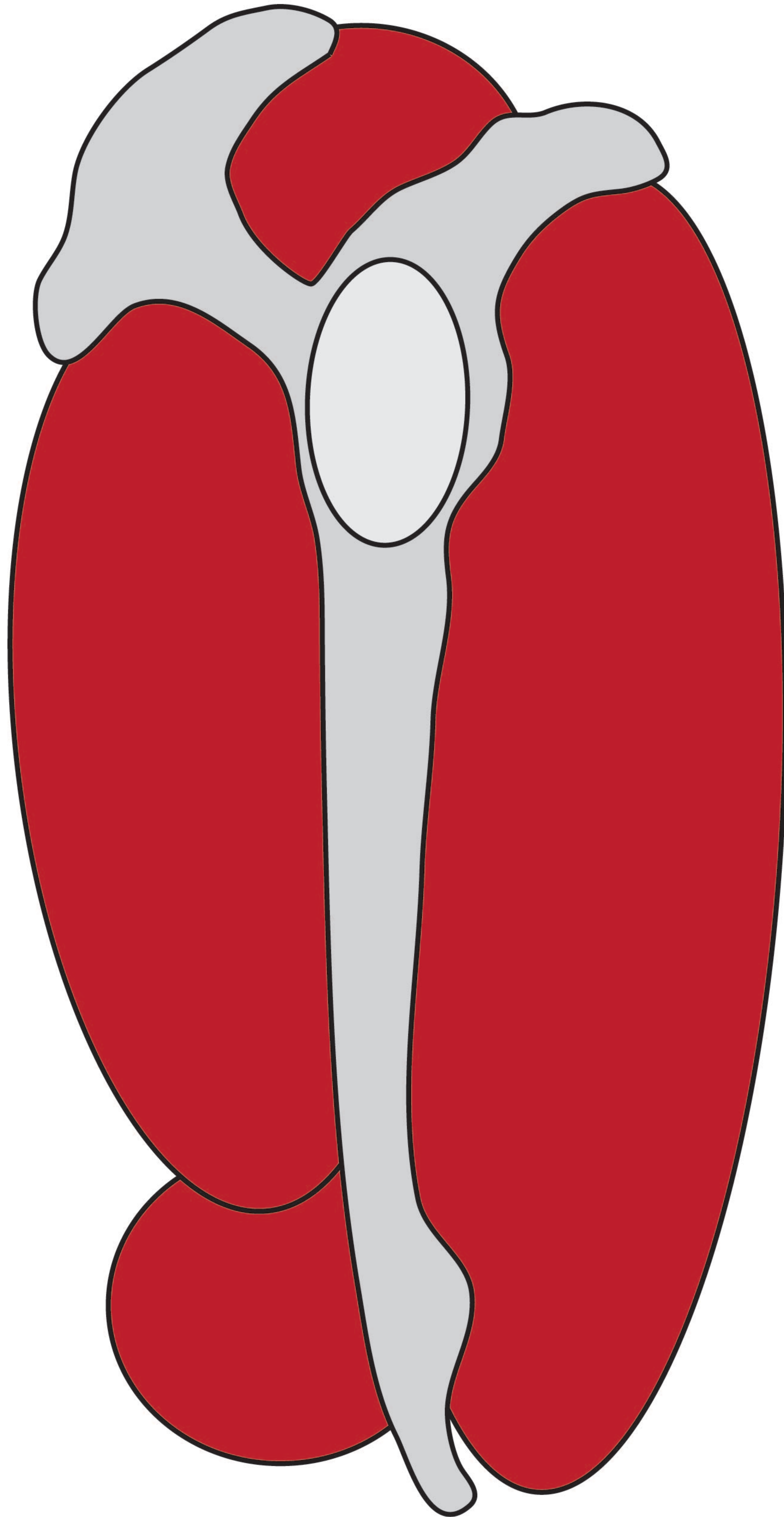

Dissection 5: The Scapula



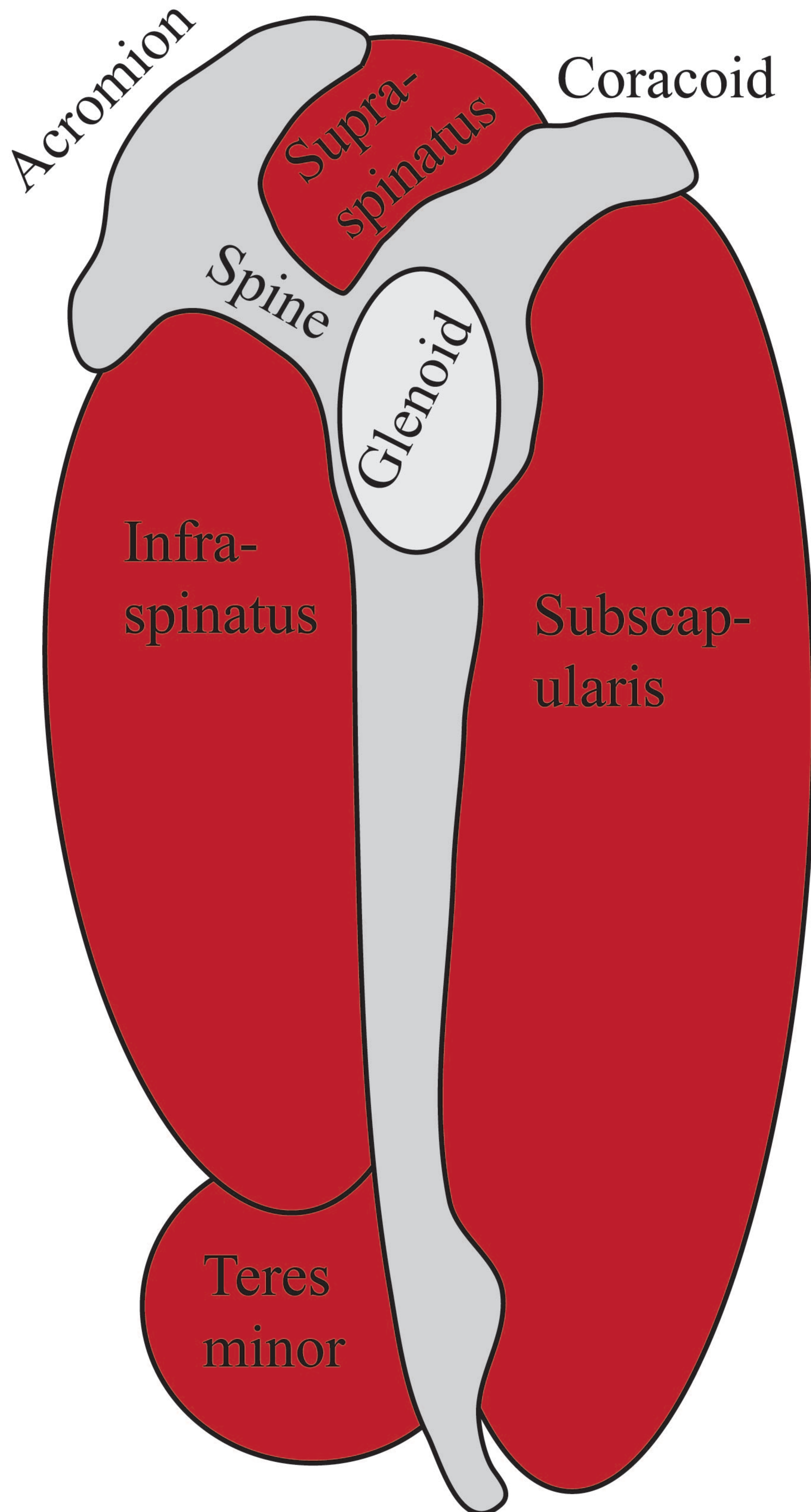

Dissection 6: The Elbow

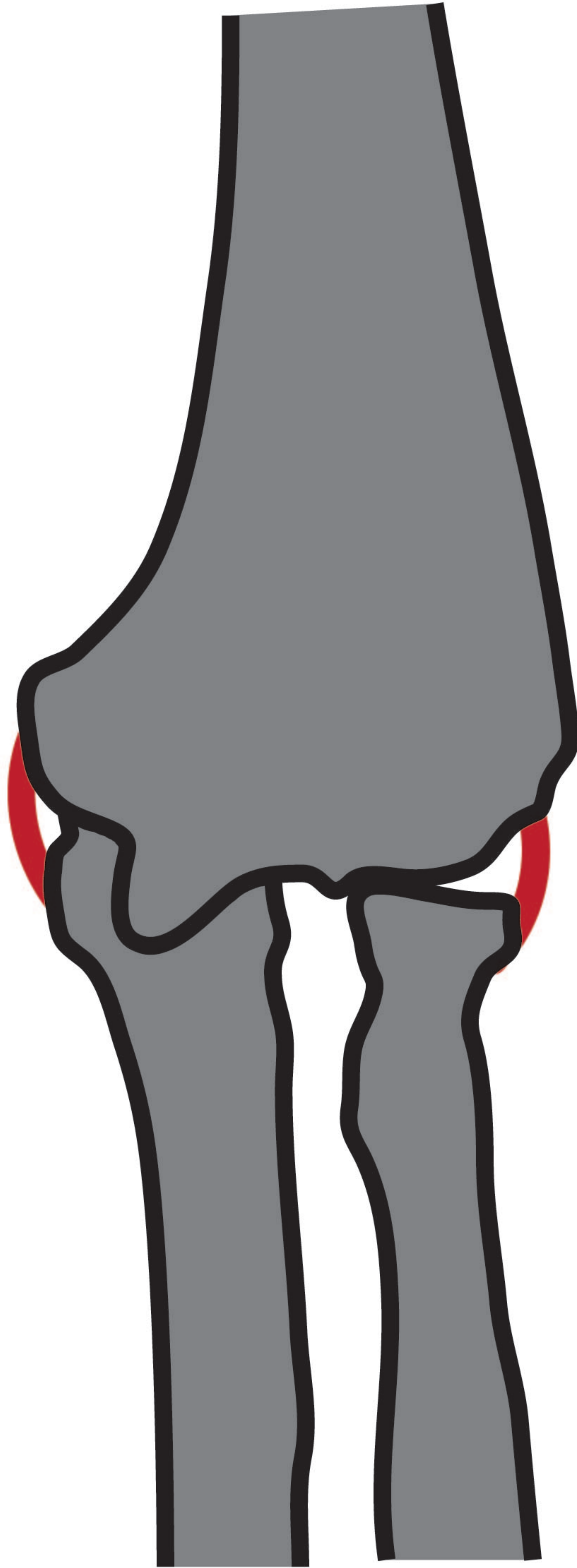

Dissection 6: The Elbow

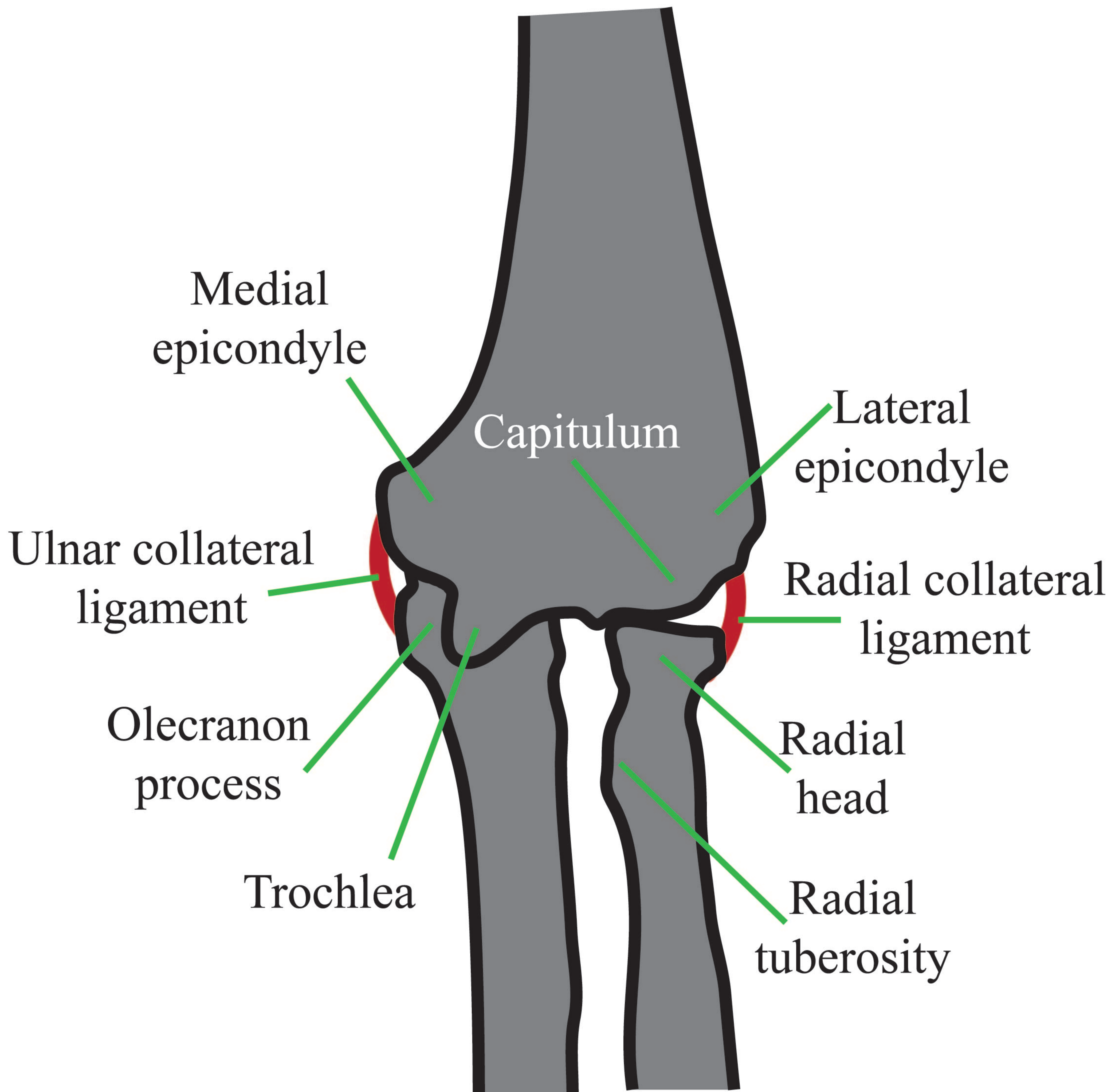

Dissection 6a: The Brachial Plexus

Roots Trunks Divisions Cords Branches



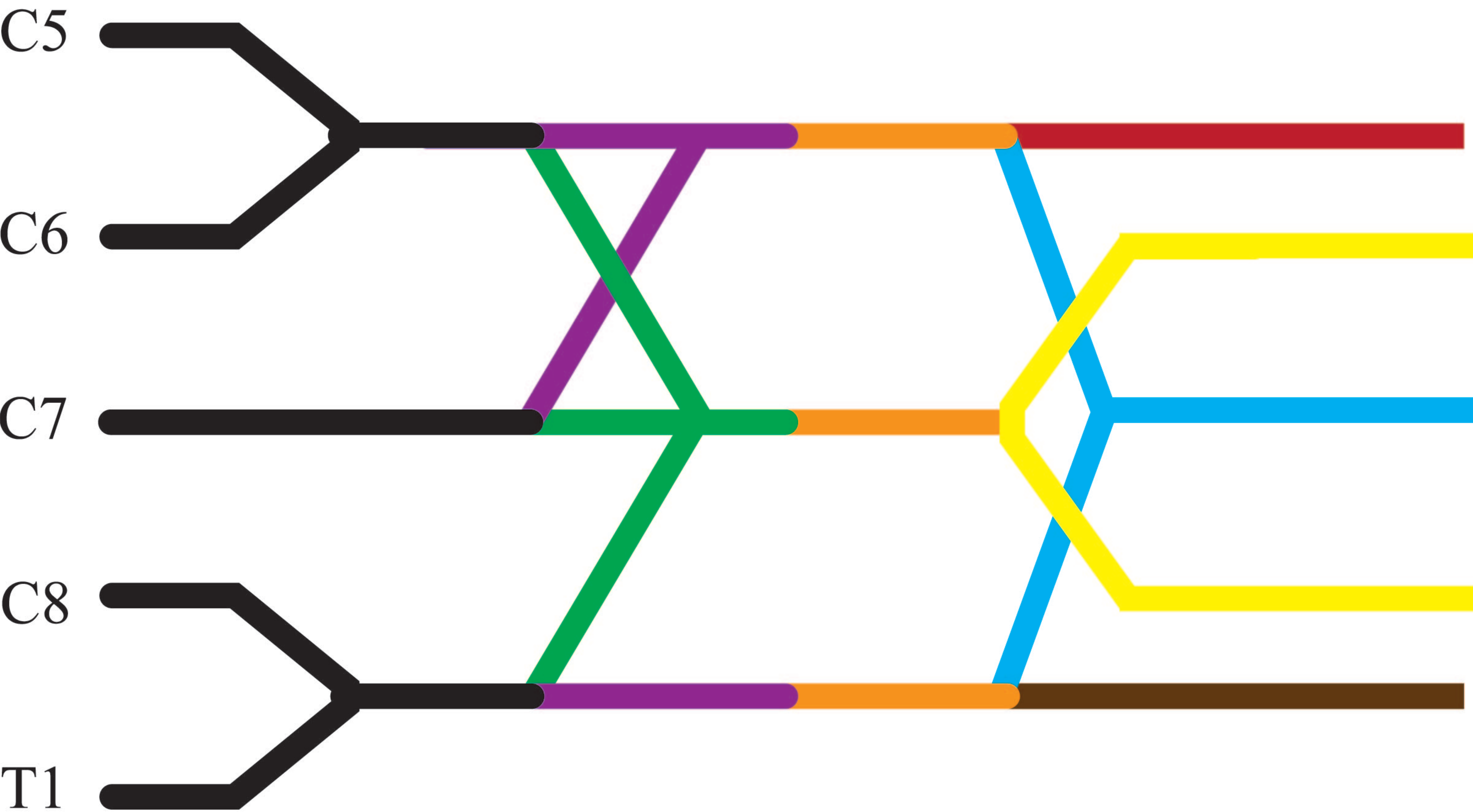

Dissection 6a: The Brachial Plexus



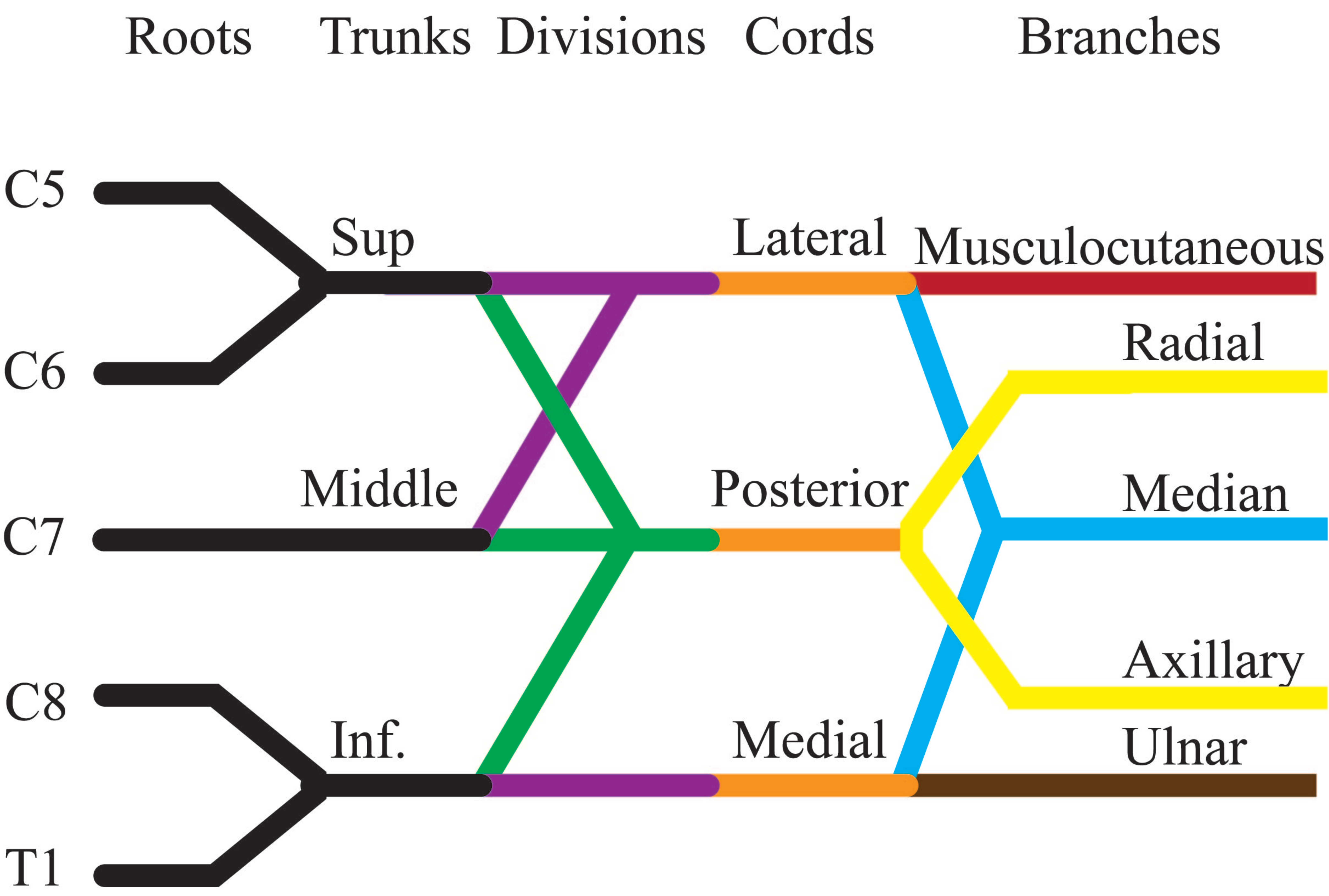

Dissection 7: The Trachea and Bronchi



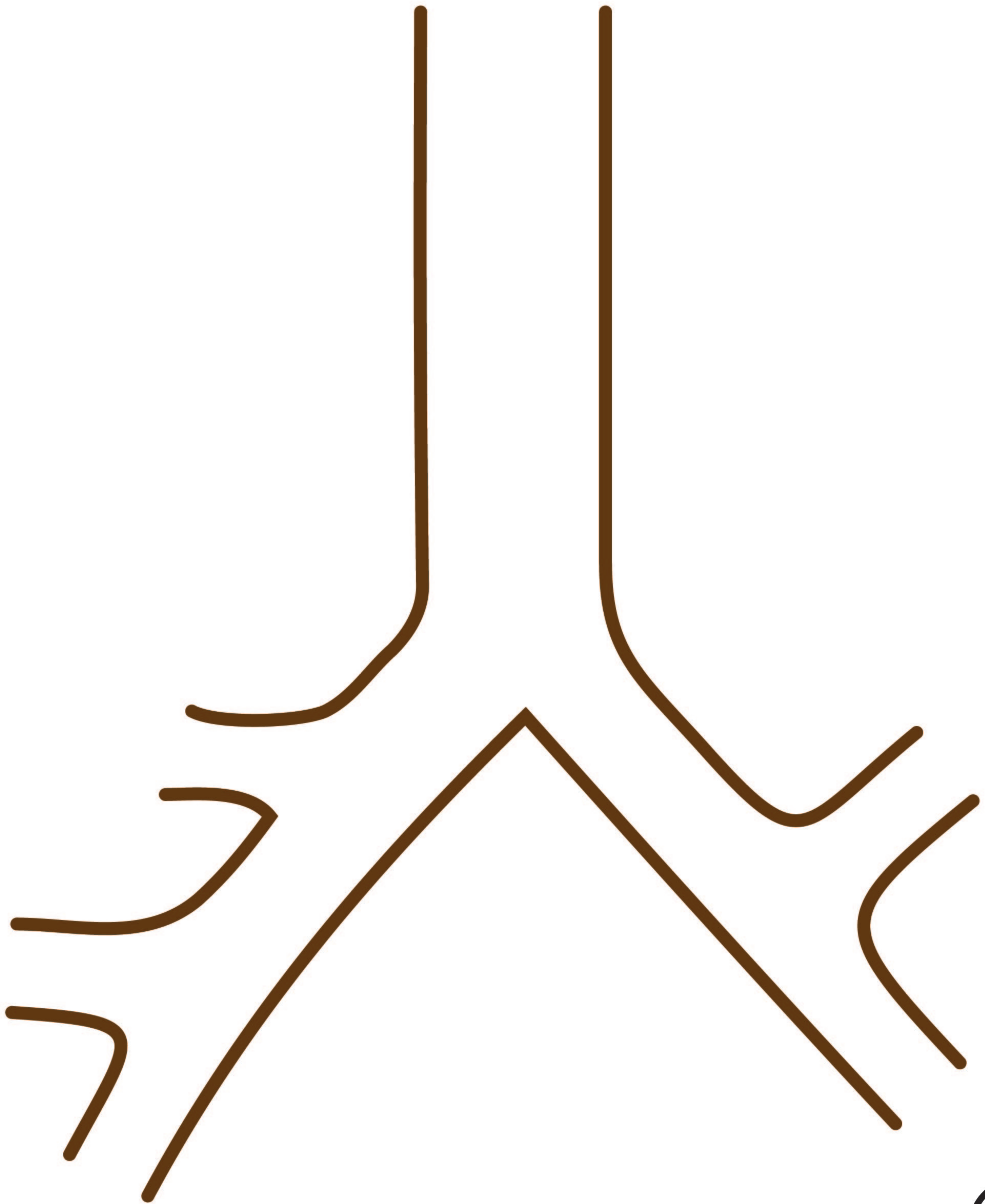

Dissection 7: The Trachea and Bronchi



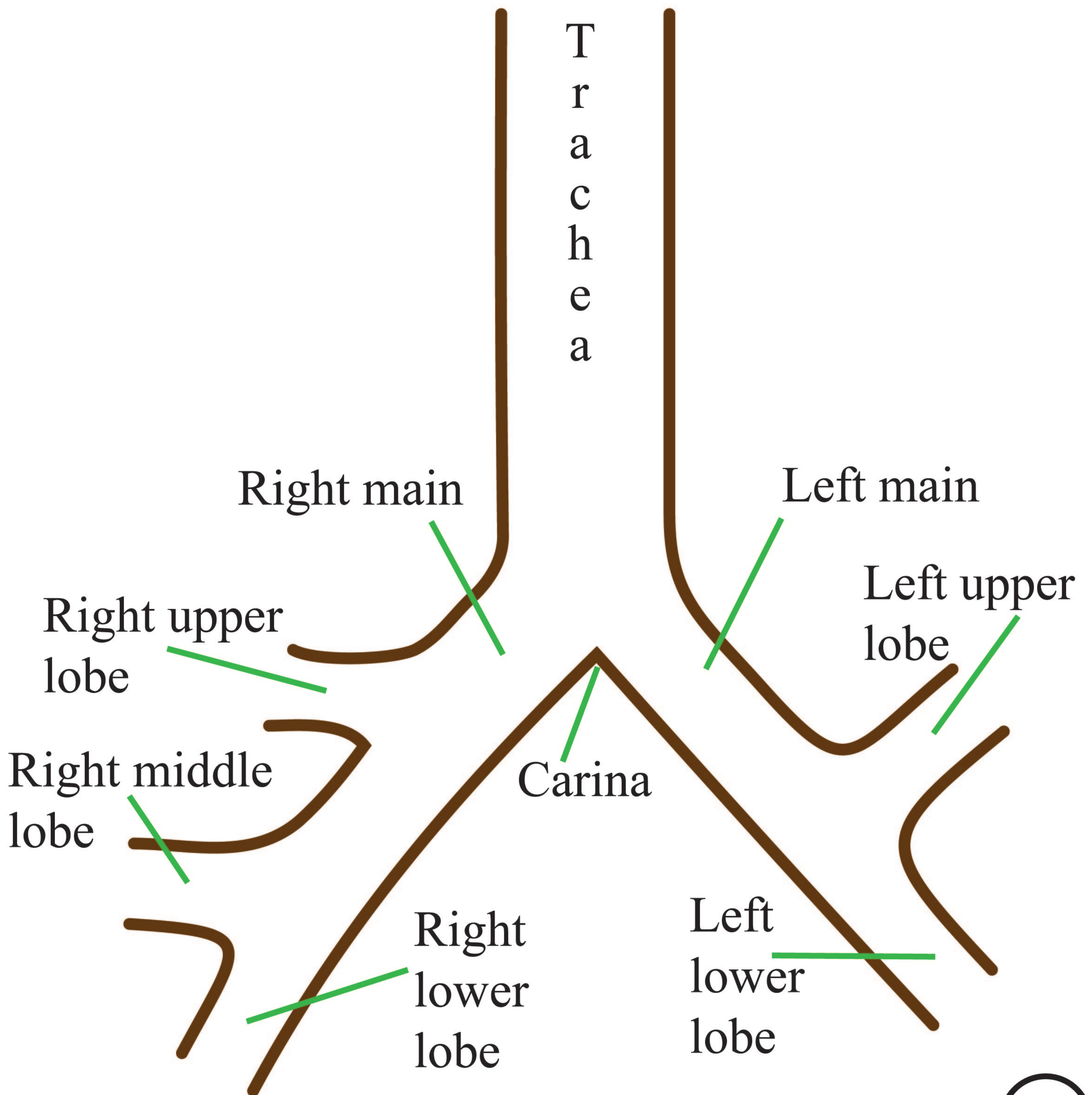

Dissection 8: The Circle of Willis



Dissection 8: The Circle of Willis



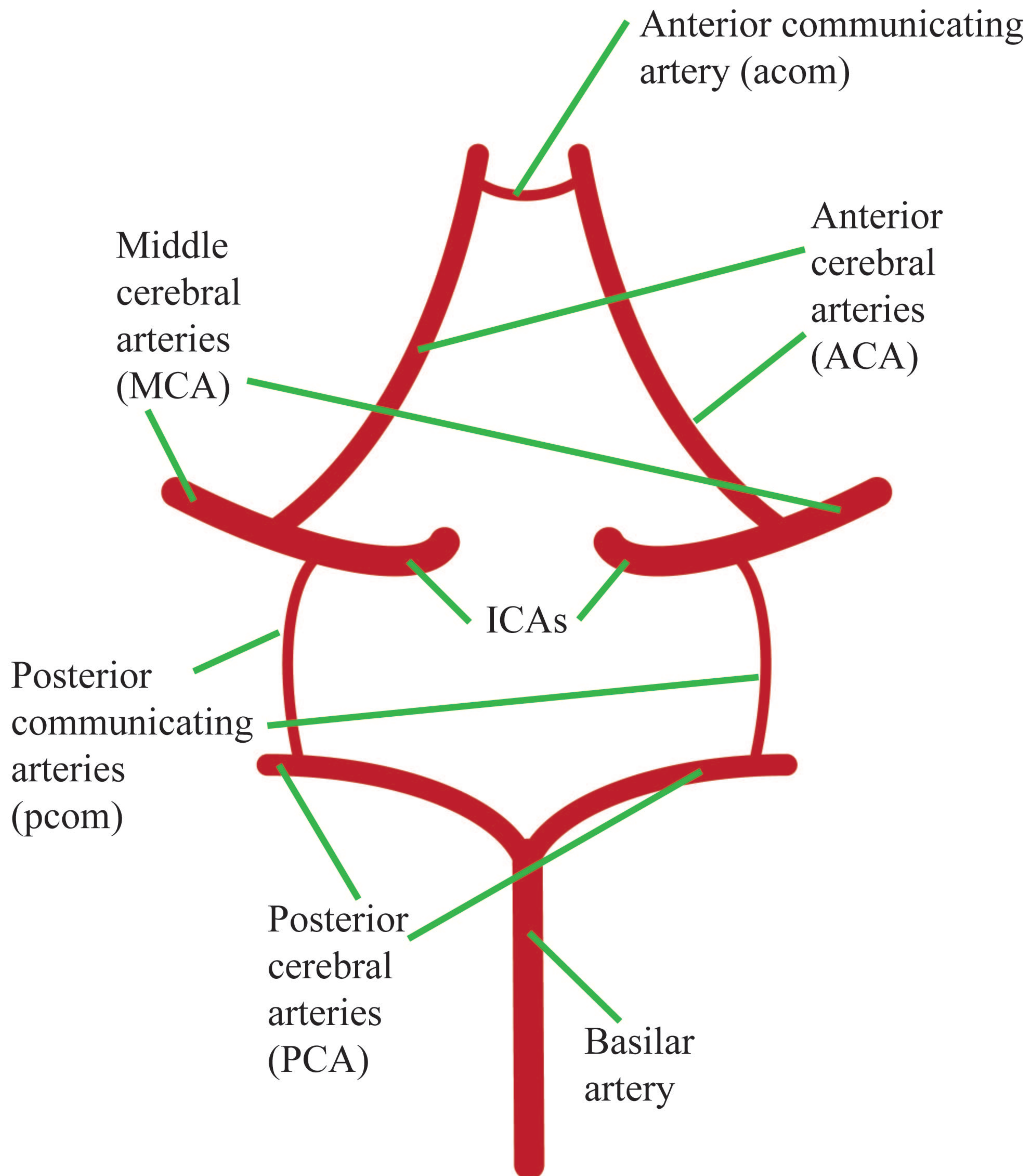

Dissection 9: The Orbit



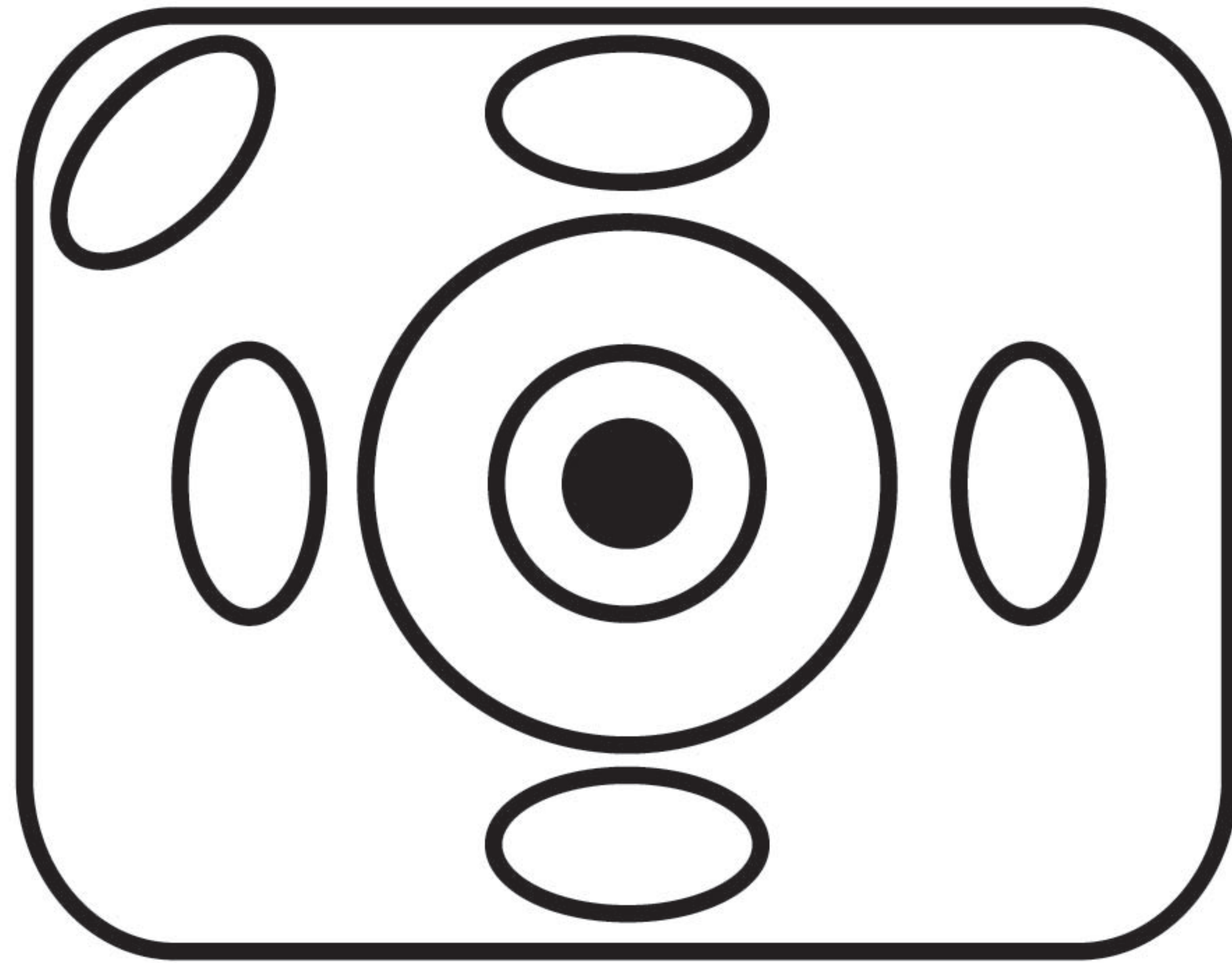

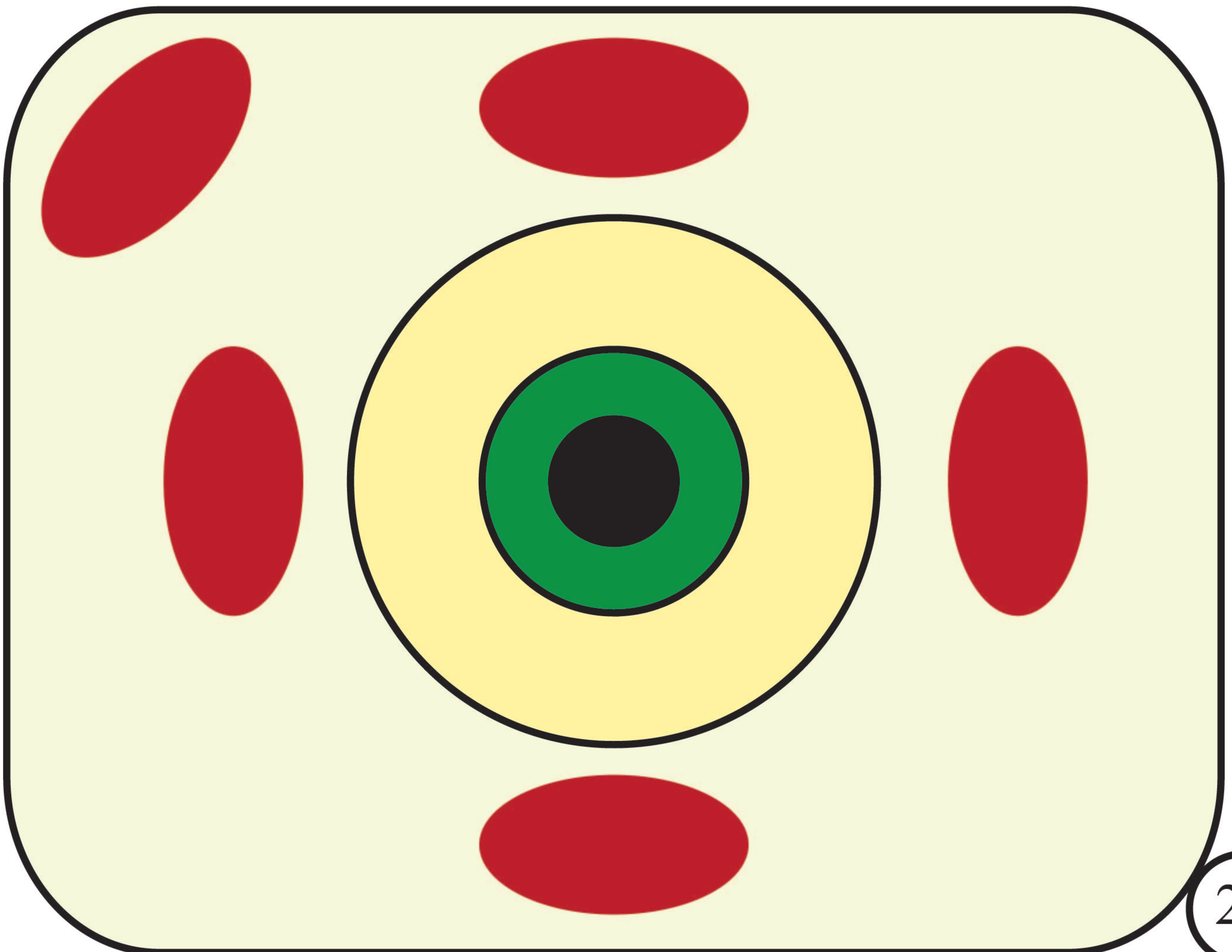

Dissection 9: The Orbit



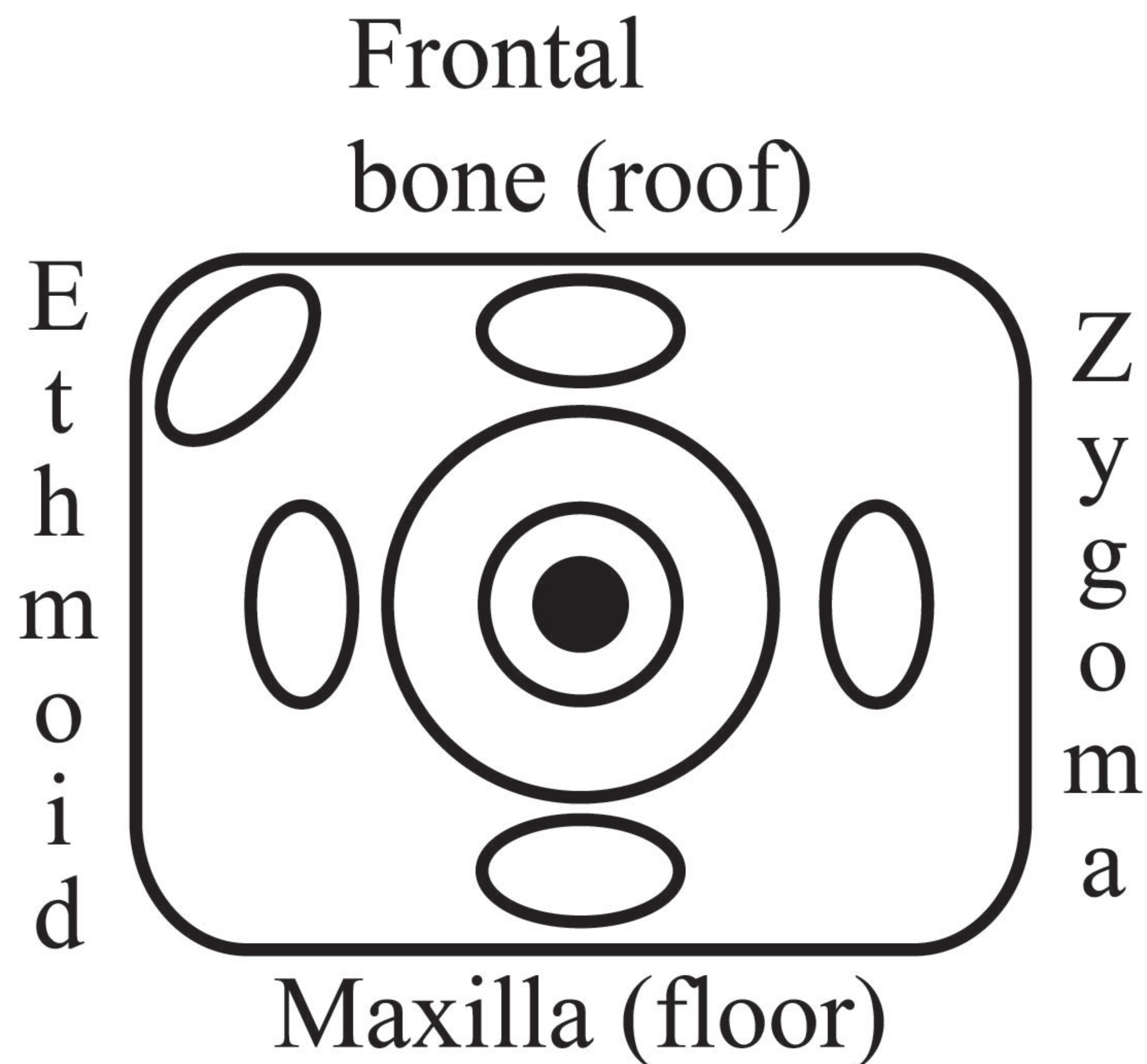

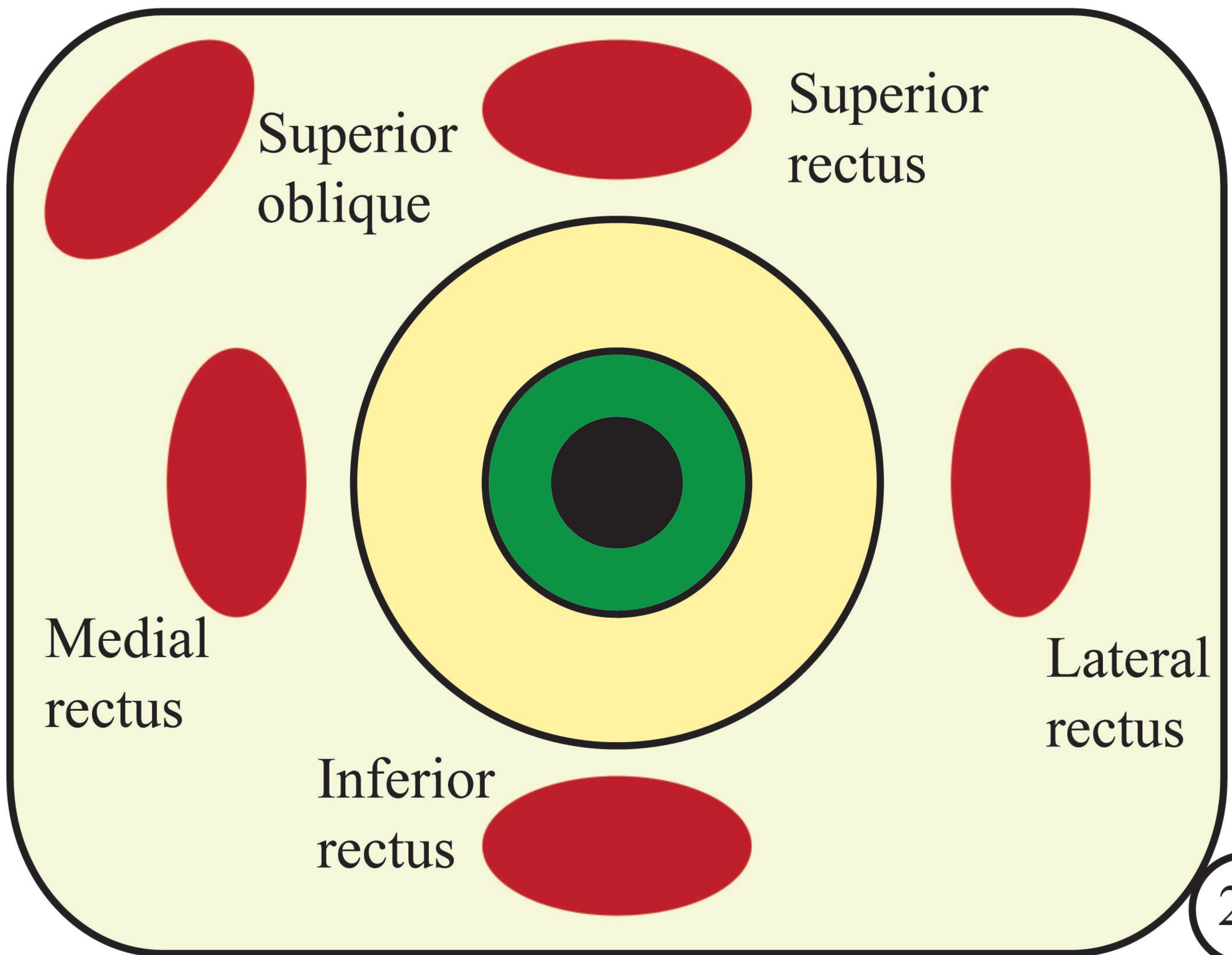

Dissection 10: The Heart



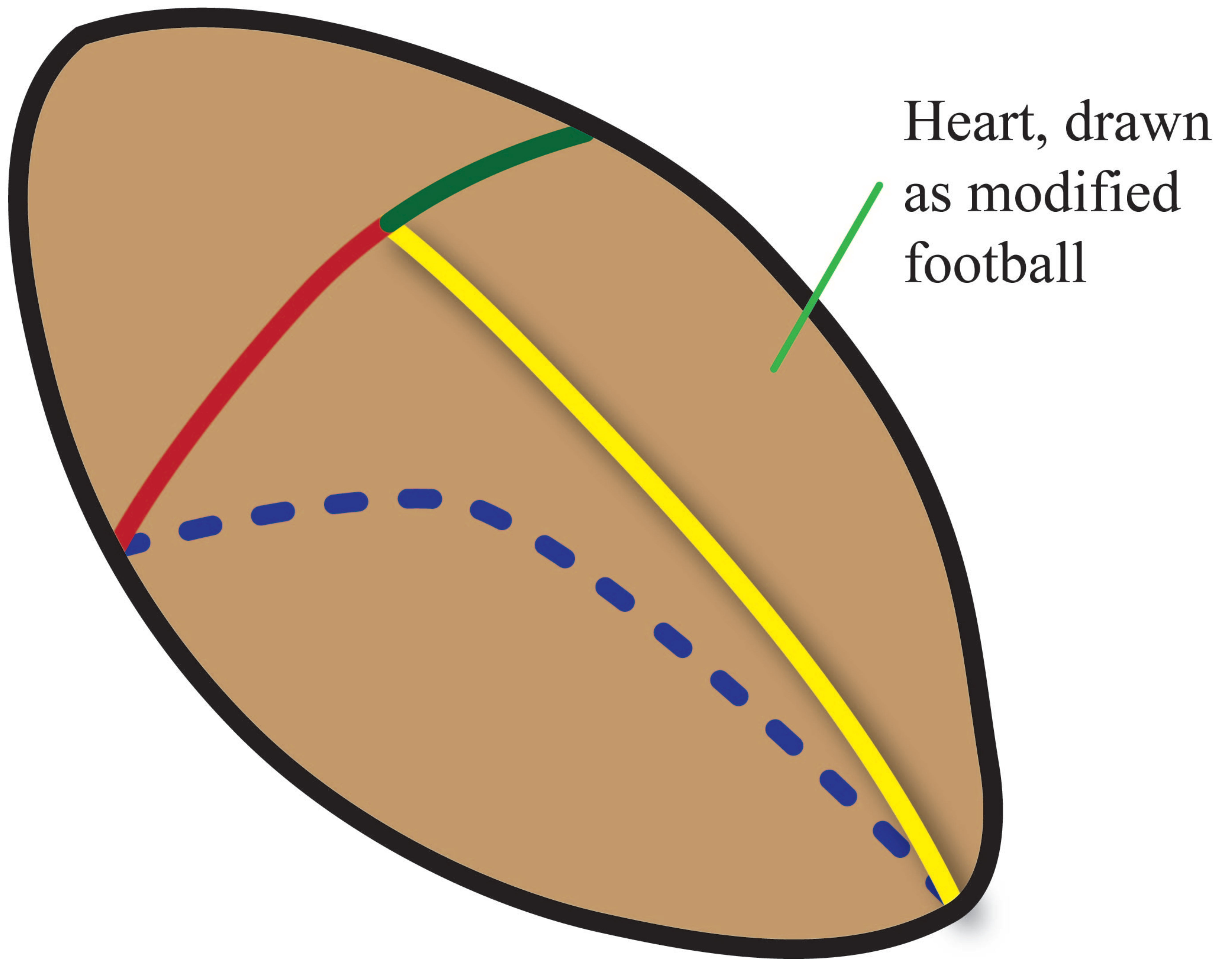

Dissection 10: The Heart



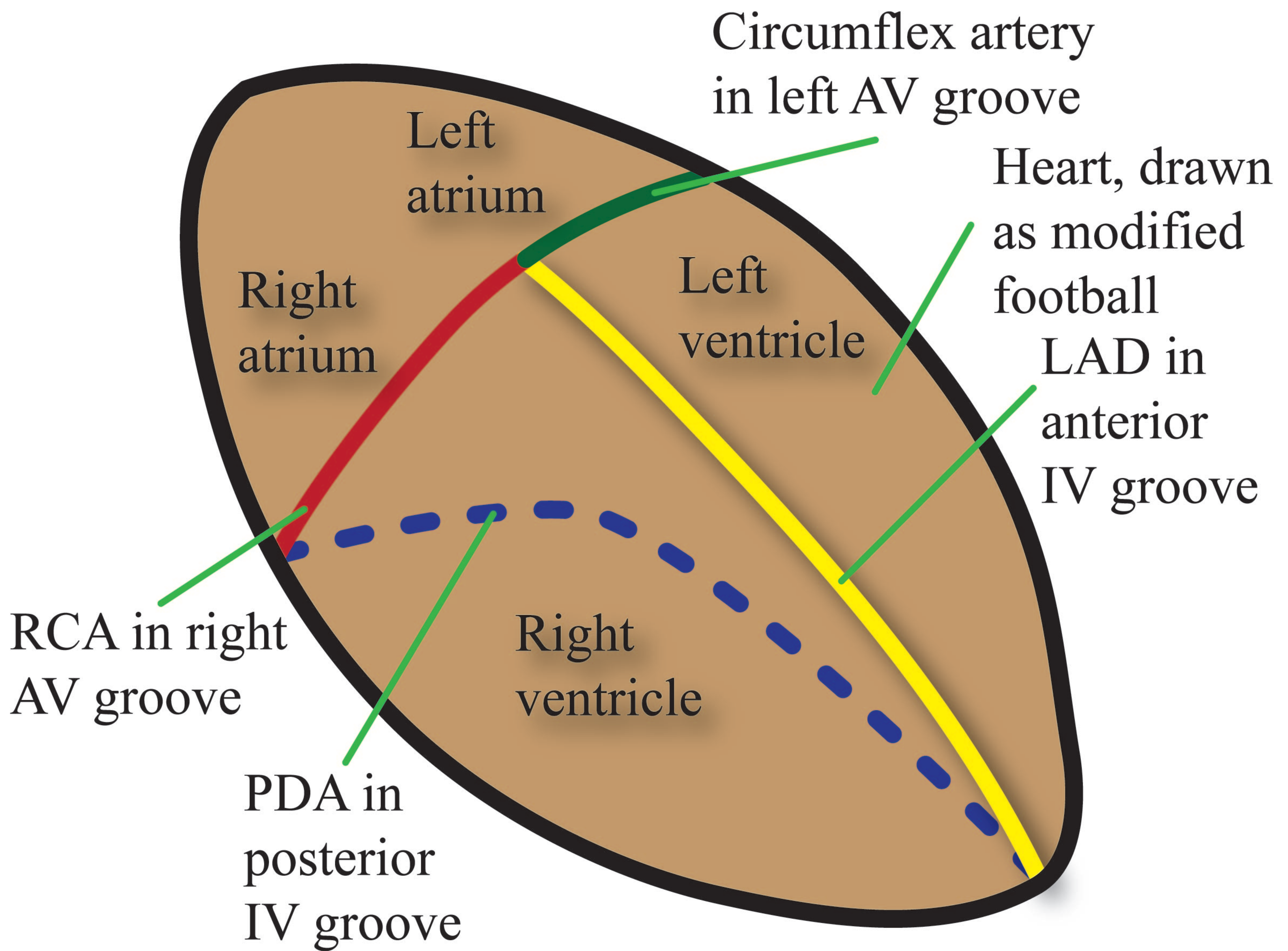

Dissection 11: The Larynx



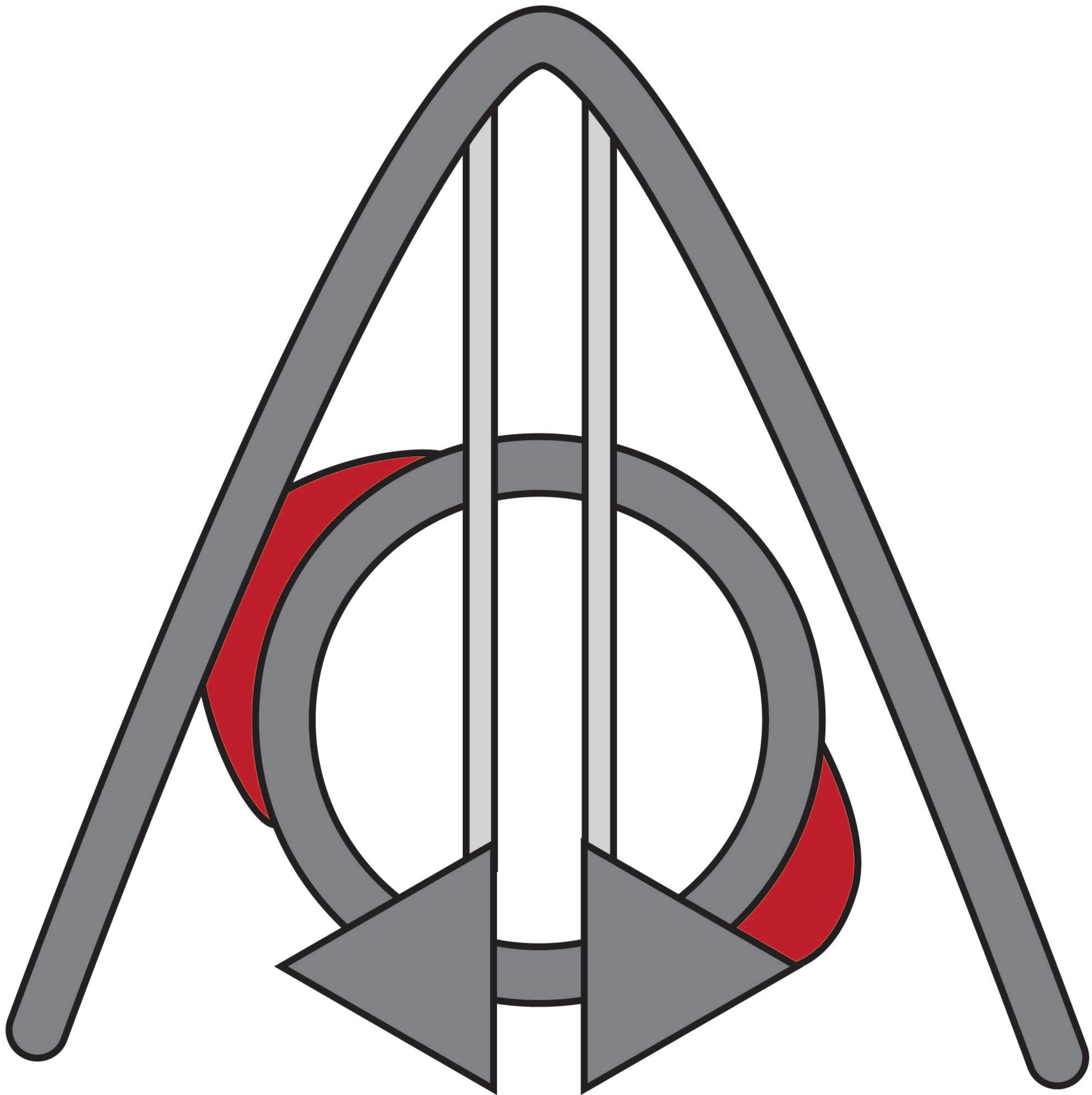

Dissection 11: The Larynx



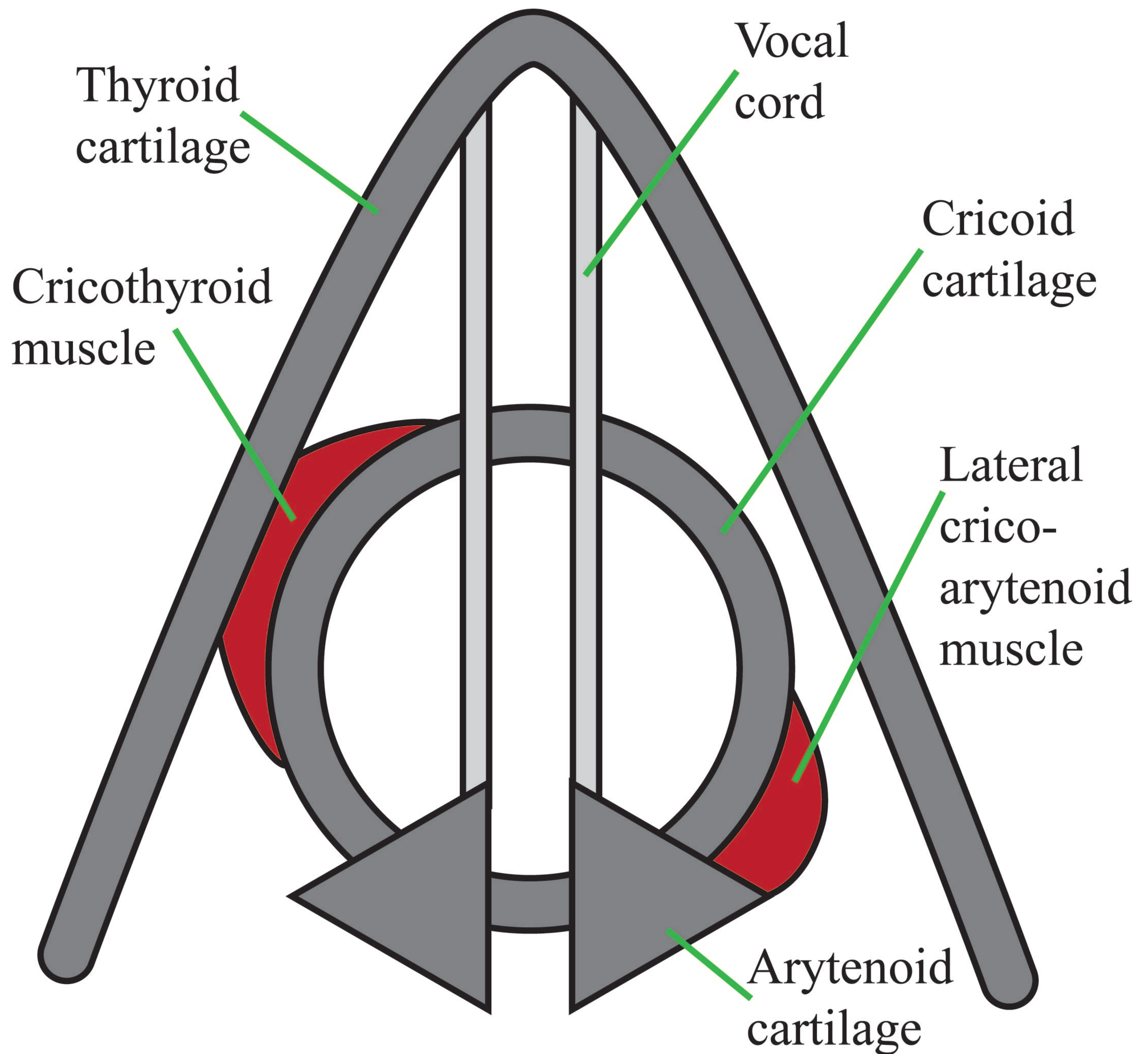

Dissection 12: The Paranasal Sinuses



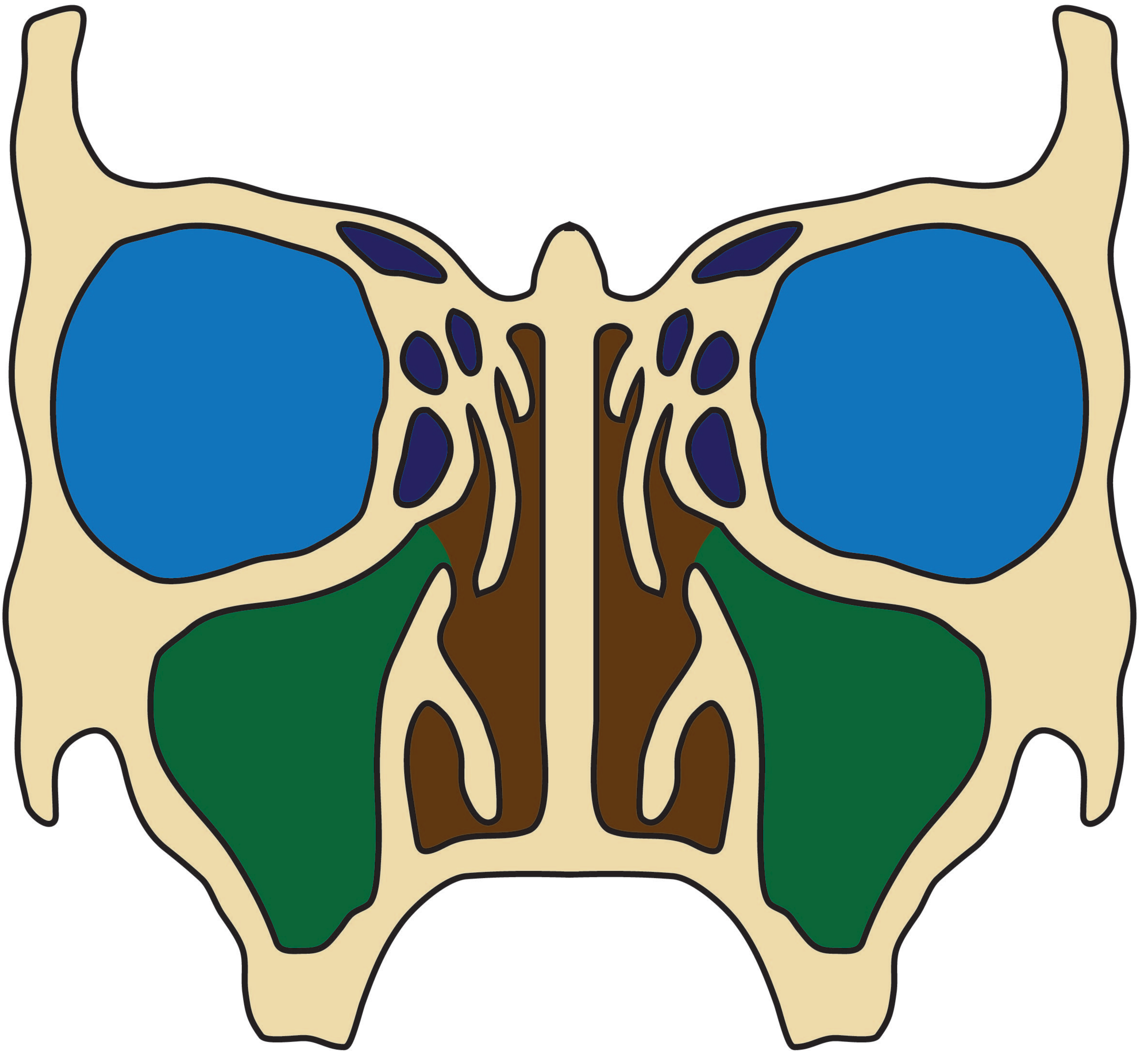

Dissection 12: The Paranasal Sinuses



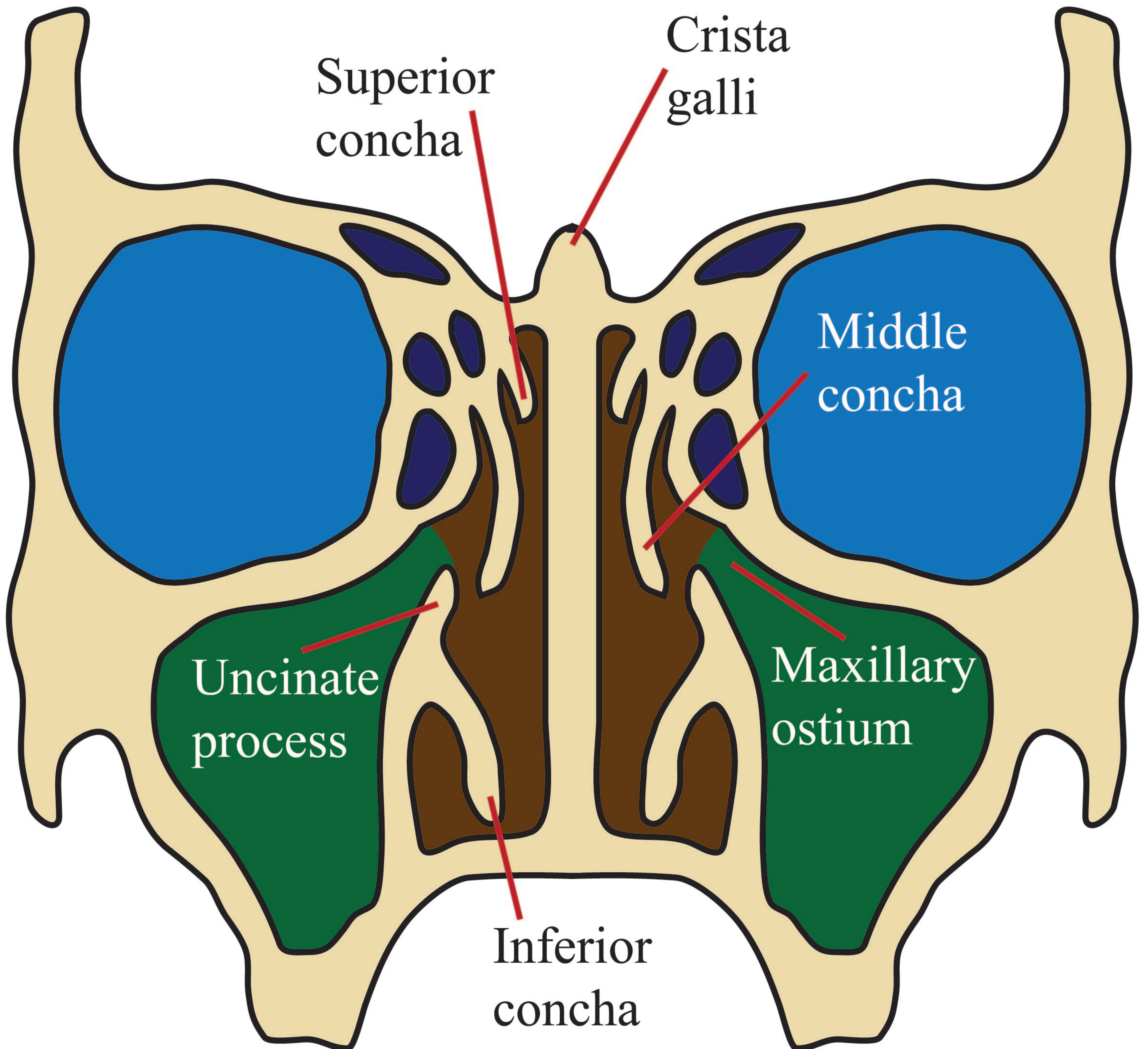

Dissection 13: The Spermatic Cord



Abdominal Wall Layer →

External Oblique →

Aponeurosis →

Internal Oblique →

Muscle →

Internal Oblique →

Fascia →

Transversalis →

Fascia →

Peritoneum →

Dissection 13: The Spermatic Cord

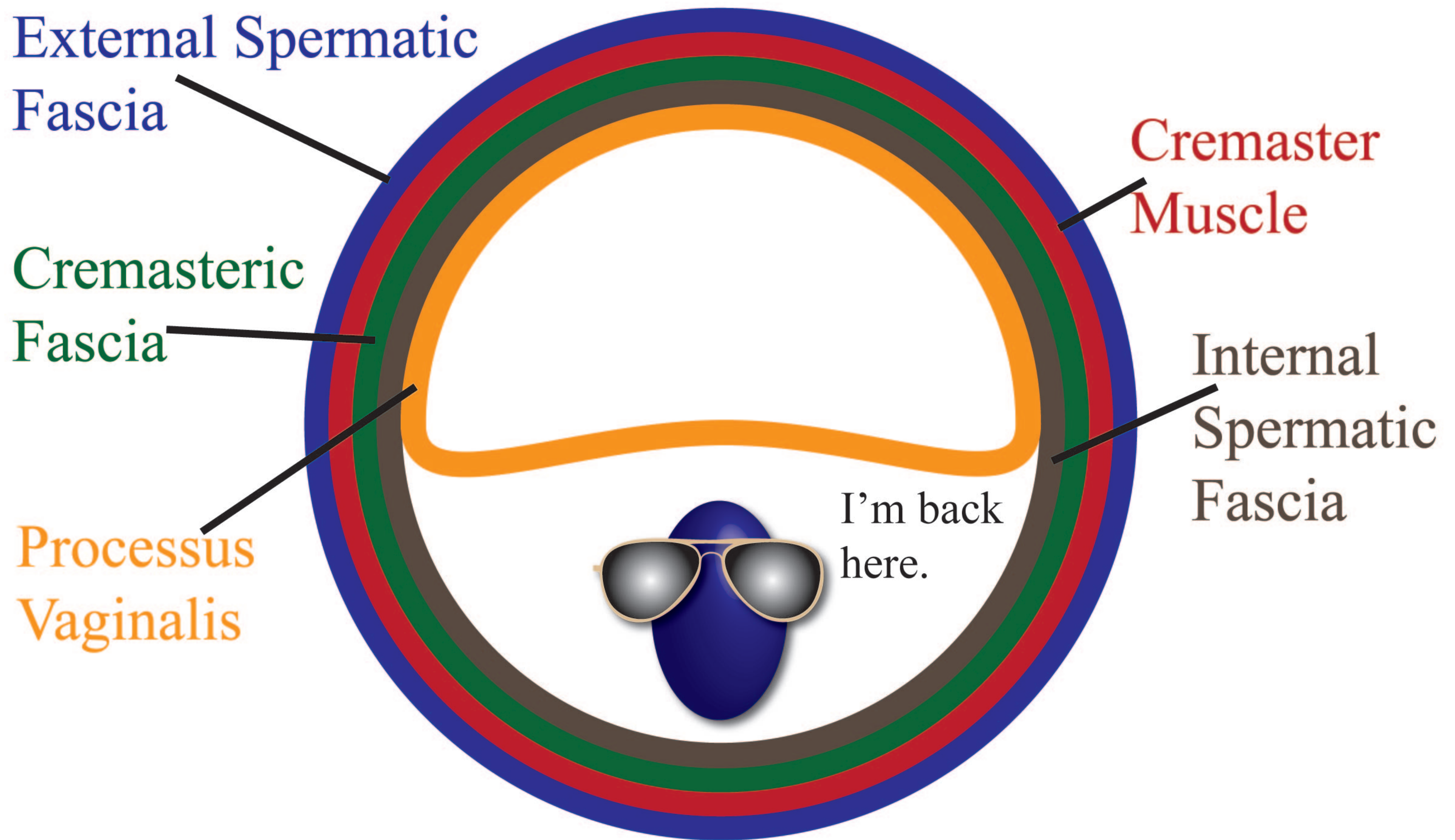

Abdominal Wall Layer	Spermatic Cord Layer
External Oblique Aponeurosis	External Spermatic Fascia
Internal Oblique Muscle	Cremaster Muscle
Internal Oblique Fascia	Cremasteric Fascia
Transversalis Fascia	Internal Spermatic Fascia
Peritoneum	Processus Vaginalis

Dissection 14: The Aorta



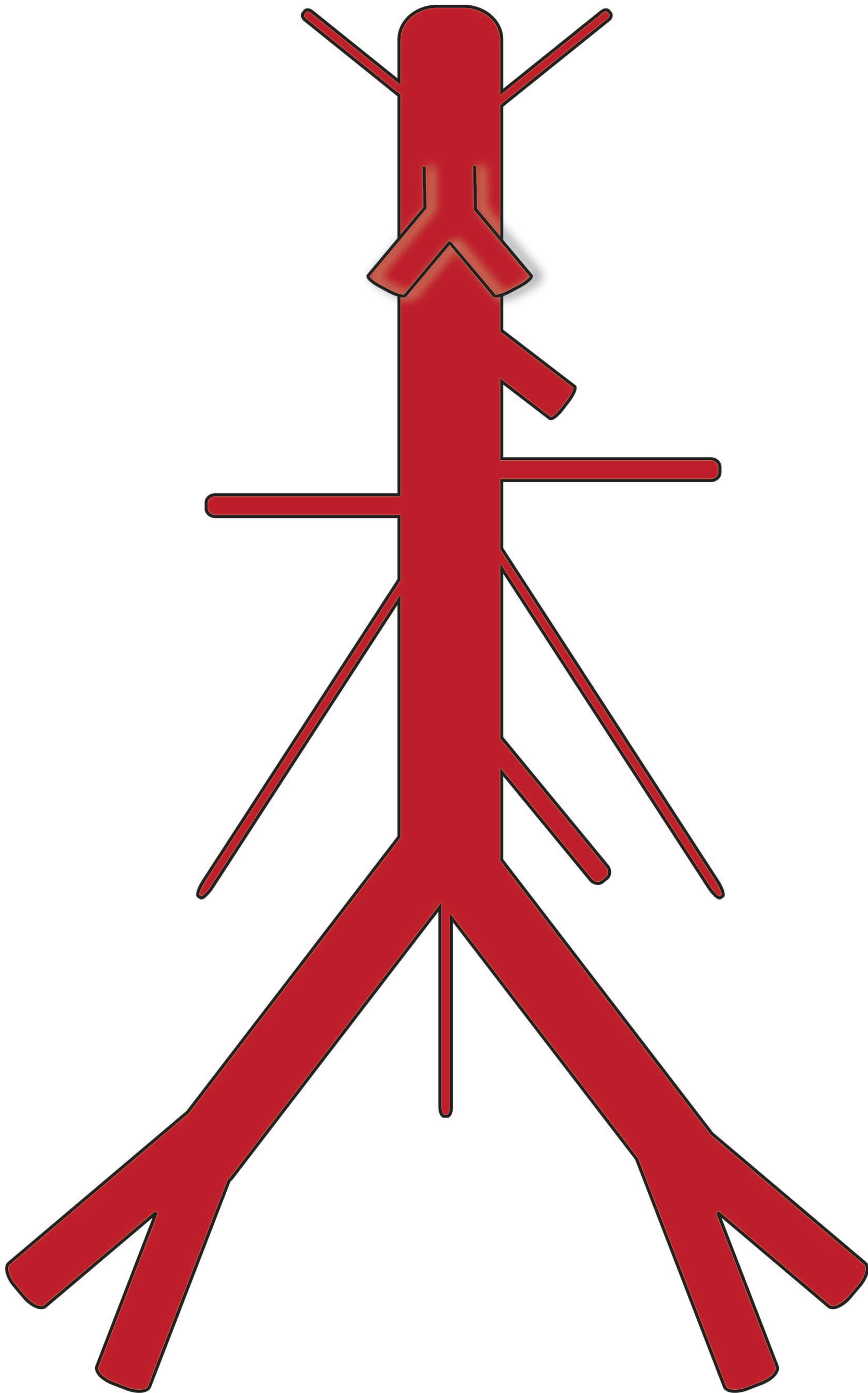

Dissection 14: The Aorta



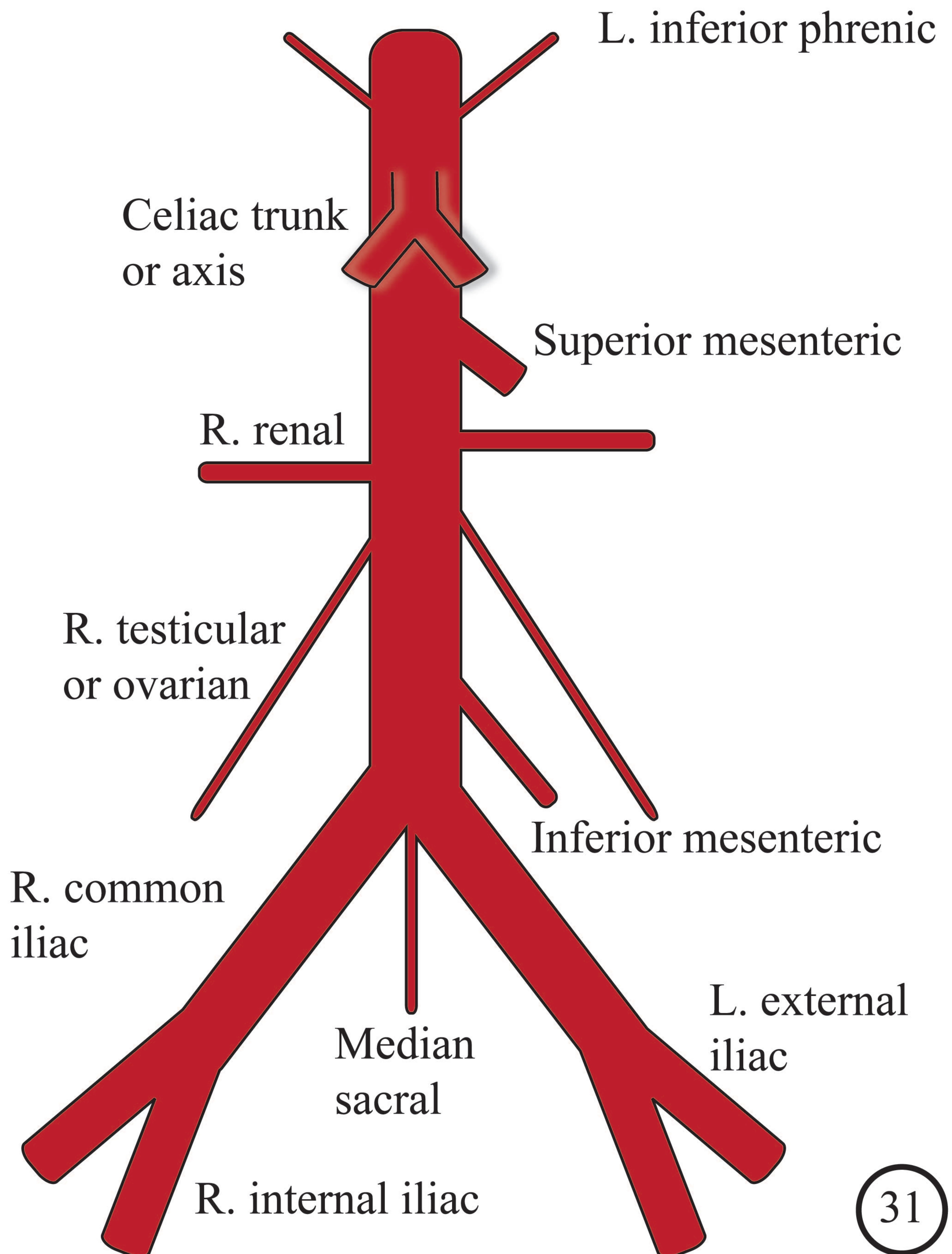

Dissection 15: The Iliac Arteries



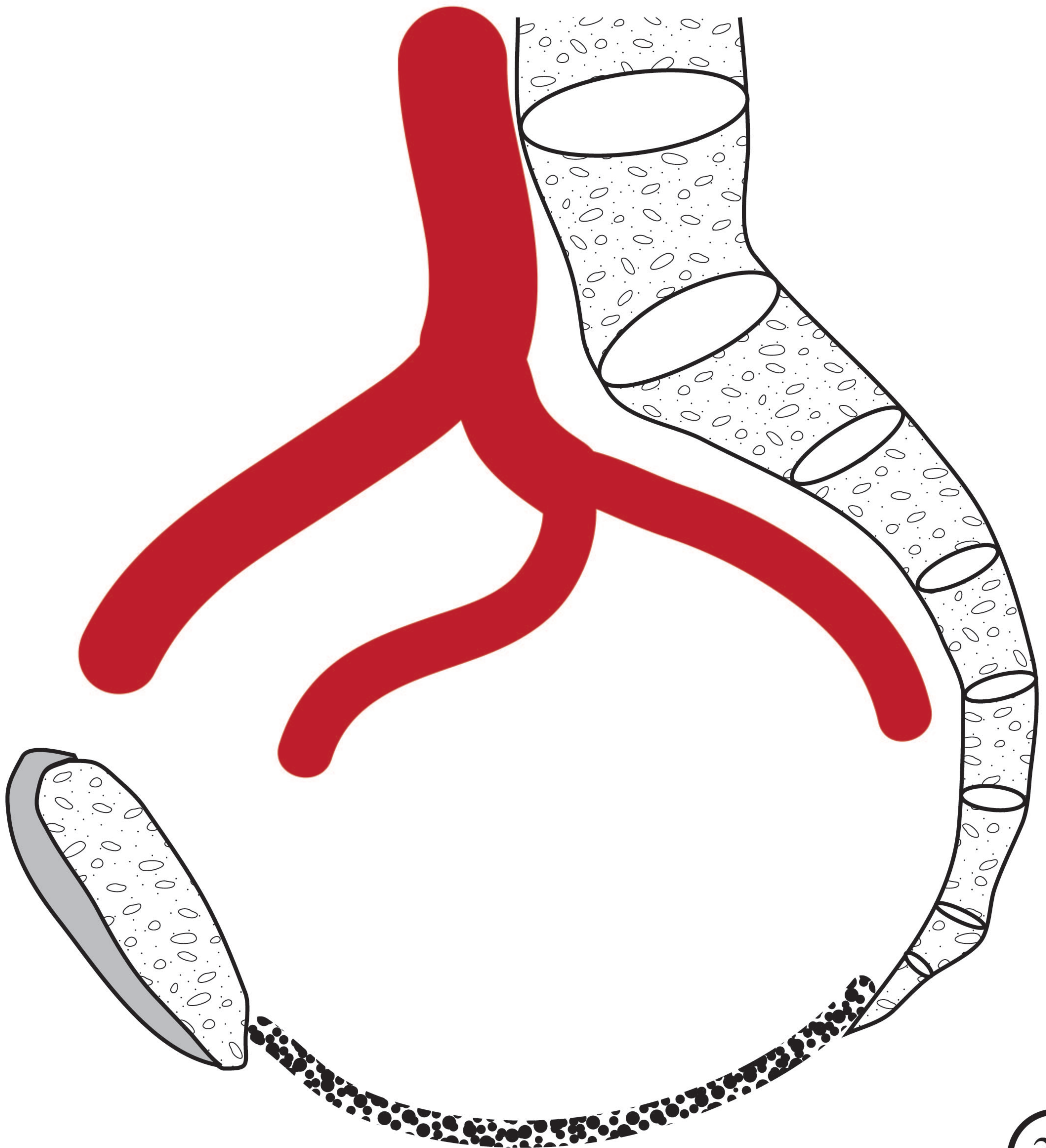

Dissection 15: The Iliac Arteries

